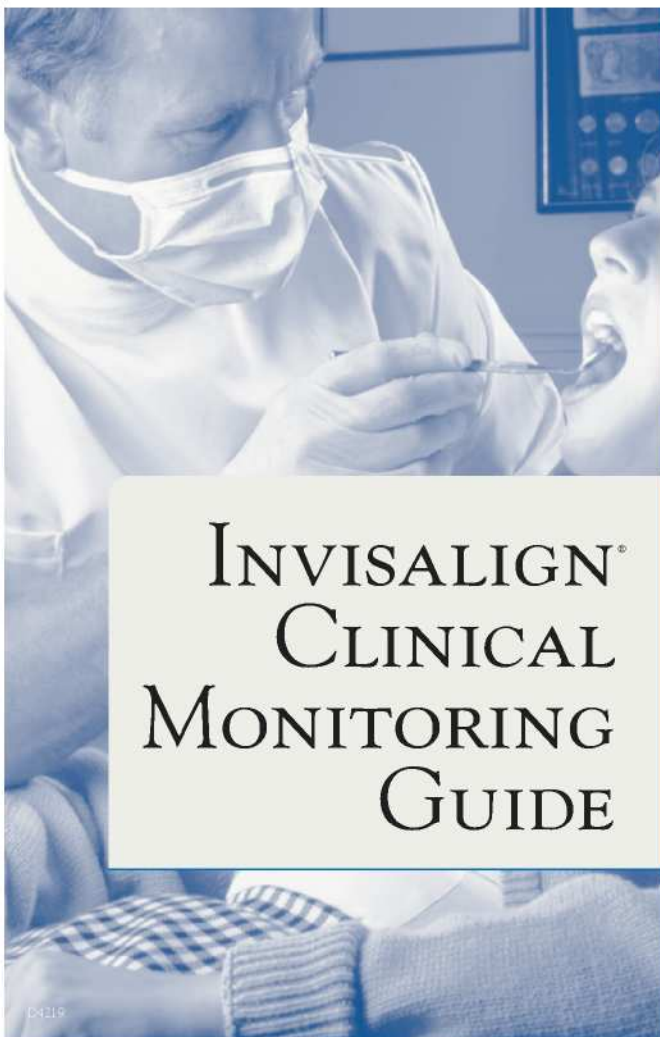
INVISALIGN® CLINICAL MONITORING GUIDE

invisalign®



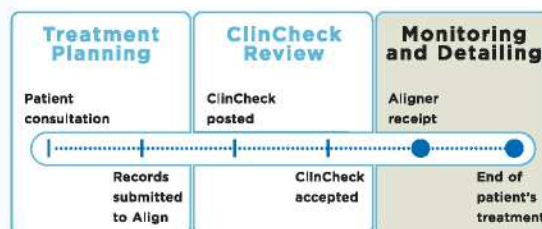

This Guide was published on August 8, 2003. As additional Tips & Techniques become available, this Guide will be updated first on the Online Clinical Education Center. An electronic and most current version of this Guide can be viewed or downloaded from the Online Clinical Education Center (www.invisalignce.com). Please check the website or with your Sales or Customer Support Representative to make sure you have the most recently updated version.

INVISALIGN[®] CLINICAL MONITORING GUIDE



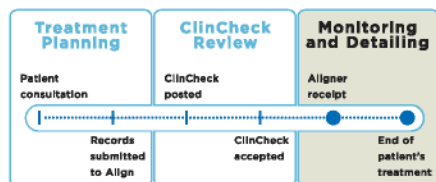

Critical steps in the Invisalign process

This Guide was published on August 5, 2003. As additional Tips & Techniques become available, this Guide will be updated first on the Online Clinical Education Center. An electronic and most current version of this Guide can be viewed or downloaded from the Online Clinical Education Center (www.invisalignncc.com). Please check the website or with your Sales or Customer Support Representative to make sure you have the most recently updated version.

THIS GUIDE IS INTENDED TO HELP THE INVISALIGN PRACTITIONER successfully monitor Invisalign treatments and address issues that may arise between receipt of Aligners from Align to the completion of treatment.

Special attention has been given to possible root causes of issues that may be encountered, solutions to these issues, and measures that can be taken to prevent the issue from re-occurring in the future.

Invisalign is a technique. Invisalign is more than a set of Aligners; it is the Aligners plus other auxiliaries used to achieve desired results. Just as with fixed appliances, a clinician should carefully monitor, adjust and plan for use of auxiliaries for successful treatment outcomes with Invisalign.

The solutions in this Guide are considerations collected from your peers. These have not all been tested in clinical trials, but rather are tips and techniques from Invisalign-experienced colleagues. Some tips have been used on many cases and some on only a few. We have tried to list these in the order that clinicians recommend them and feel they work successfully. It is at your discretion to use them where appropriate to get the results you want with Invisalign.

We hope you find this Guide useful. Please do not hesitate to contact us with additional Tips & Techniques (tips may be submitted through the Online Clinical Education Center at www.invisalignncc.com) that will continue to expand the body of clinical knowledge around Invisalign.

With best regards,

Align Technology, Inc.

ALIGN
ALIGN TECHNOLOGY, INC.

Key considerations for using Invisalign effectively

This Guide will help you quickly address issues that you may encounter during Invisalign treatment.

WHEN MONITORING TREATMENTS, FROM TIME TO TIME YOUR patient's teeth may not track to plan. In these instances, it is good to generally keep in mind that this occurs for two fundamental reasons.

- 1. INSUFFICIENT SPACE**—Do the teeth have enough room to move? Often teeth get tied up due to lack of space, particularly due to contact binding. This may be due to insufficient interproximal reduction (IPR), other force systems within the Aligners, or treatment plans that have not been thought through sequentially, stage by stage.
- 2. INSUFFICIENT FORCE** (Aligner contact with tooth or attachment)—Are the necessary forces present to ensure movement? Insufficient force may be due to the prescribed treatment plan or ClinCheck in which certain movements were not included, lack of attachment engagement, insufficient time for the movement to express, or inherent difficulty overcoming selected movements:
 - a. An unengaged attachment will not provide sufficient force. *Not having an attachment engaged is like having a wire not fully engaged in the slot of a fixed appliance.*
 - b. Time to express—Teeth may “lag” behind the Aligner due to differences in bone biology from patient to patient, material stress relaxation, or lack of patient

compliance. Simply extending Align wear-time may allow the movement to be expressed more completely. *Moving ahead too fast in an Aligner is like changing a wire in fixed that has not fully expressed itself.*

- c. Challenging movements—Like fixed appliances, some movements with Invisalign are more predictable than others. Less predictable movements, such as absolute extrusions, rotation of round teeth and large translations, may require auxiliary appliances (buttons and elastics, sectionals, etc.)

CAREFUL MONITORING OF TREATMENT WILL HELP CATCH ISSUES before they become a problem. To prevent issues from occurring, we have found that thoughtful and successful Invisalign clinicians perform the following at every patient appointment:

1. Have patients arrive with the previous stage Aligner and the current Aligner, so you can evaluate any fit concerns that may arise.
2. At each appointment, review 4 things:
 - a. That the current Aligner is a good fit.
 - b. IPR instructions (track the amount of IPR performed according to the patient chart).
 - c. The condition and engagement of attachments. Teach the patient what to look for in attachment fit.
 - d. Evaluate for tight contacts with unwaxed floss and relieve with finishing strips if present.
3. Check actual results versus ClinCheck every 4-8 stages. Some doctors find it useful to print the patient's ClinCheck and place these in the patient's chart. Use this as a guide to track actual versus modeled progress regularly.

4. Use ClinCheck as a tool to educate your patient. Explain what is occurring and have the patient help monitor treatment (flossing to check for contacts and using a pencil to outline the attachments to ensure attachment engagement) [see p. 31].

5. Plan to Detail—the adjuncts, tips and chairside tools found throughout this Guide will help with final detailing and should cut down on the need for Refinement and Mid-Course Correction. Refinement and Mid-Course Correction may be used as secondary methods of achieving desired results. Neither option should be viewed as a failure and in fact may be needed in a portion of treatments, depending on the complexity of the case. [For definitions of terms used throughout this Guide, see the Glossary, pp. 40–41.]

6. After finishing treatment, learn from your results. Review your first ten ClinChecks against the actual results to help you plan treatment more effectively on future cases. There is a learning curve with Invisalign.

FINALLY, ALWAYS KEEP IN MIND THAT THE 4 KEYS TO ENSURING consistent, quality treatment outcomes require that doctors:

1. SUBMIT HIGH-QUALITY RECORDS (particularly PVS impressions and photos)

The #1 reason for poor Aligner fit is an incomplete or distorted impression.

- Poor dental data ultimately leads to poor-fitting Aligners which lead to sub-optimal outcomes.
- If your office needs help with impression or photo-taking or has had impressions sent back to you from Align, please contact your Sales Representative or read the guides¹ on the Online Clinical Education Center.

2. BE DETAILED WHEN TREATMENT PLANNING

- The more specific you are with your instructions, the better your Align technicians will be able to provide an initial setup that meets your expectations.
- Begin with the end in mind. Depending on the type of case or movements planned, you may need to plan ahead for the use of auxiliaries.
- Recognize the default ClinCheck setup standards and know how to overcome them.

You may override this setup by checking The “ClinCheck Objectives” box (Box 13, see below) on the Prescription & Diagnosis form. If you check “Perform less predictable movements to achieve a more ‘ideal’ ClinCheck,” you will override the standard setup. When you check this box, less predictable movements will be included in your treatment plan. While your desired goals might be achieved with Invisalign alone, they more than likely will require auxiliary work that you and your patient should expect.



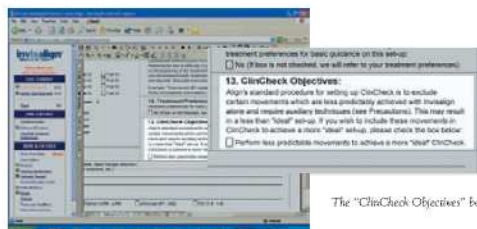

The “ClinCheck Objectives” box

¹ See: PVS 3-step Guide: <http://www.invisaligncc.com/consistent/pdf/pvs.pdf>;
PVS Troubleshooting Guide: http://www.invisaligncc.com/consistent/pdf/PVS_Troubleshoot.pdf;
Photography Guide: <http://www.invisaligncc.com/consistent/pdf/PhotographyGuide.pdf>

3. REVIEW CLINCHECK CAREFULLY

- ClinCheck is a virtual representation of a doctor's intended treatment plan.
- Align Technology is a lab with technicians who interpret the directions on your treatment plan. The more specific your comments and modifications, the closer you will get to your desired setup.
- Tips for comments: Be tooth/teeth specific; Specify size (mm) and direction of movement; Avoid non-specific instructions such as "align," "more," "a little," "a lot." Example: Instead of "improve anterior esthetics," improve communication by writing: "Add 5 degrees of mesial in rotation to the upper left central and 10 degrees mesial crown tip to the upper left canine."

4. MONITOR CAREFULLY AND PLAN TO DETAIL

- Invisalign is a technique. Monitoring and detailing are critical to achieving consistent, quality treatment outcomes, whether you use Invisalign alone or with auxiliaries.
"I view my role as getting the teeth to fit into each Aligner."
—Ray McLendon, DDS, Houston TX
- Keep this Guide handy to help address issues as they arise, and follow the keys outlined above to reduce the likelihood of their occurring in the first place.

How to use this Guide

Each page in this Guide is designed to assist you in identifying root causes and solutions for most of the issues you might encounter during the course of Invisalign treatment. In addition, references to in-depth instructional materials are provided in any instance where they are available, as well as notes that should help you prevent the recurrence of these issues.

Begin on the Contents page (page v), where all the issues addressed in this book are listed in order of frequency of occurrence. After identifying the general issue that best fits your situation, locate the page upon which your specific issue is presented.

The following format is used throughout the book to address the various issues:

The diagram illustrates the format used throughout the book to address various issues, using a sample page titled "Handling tooth-specific movements" as an example. The sample page is divided into several sections: "General issue", "Specific issue, listed in order of frequency of occurrence", "Potential root causes, listed in order of probability", "Possible solutions, listed in order of likelihood of effectiveness", "Related photos or issues or techniques", "Helpful references, listed to correspond with order of solutions", and "Prevention notes to help avoid the recurrence of each root cause". The diagram shows how these sections are organized and how they relate to the overall issue being addressed.

PLEASE NOTE: The Invisalign Online Clinical Education Center is abbreviated throughout this Guide as "Online CEC". It is located at www.invisaligncec.com.

Contents

Glossary 40–41

References . . .42

Index 43–45

Credits 46

1. Managing Aligner fit and seating

General fit issues (Aligners are not seating well, >1 mm) . .	1
Aligner popping up when forced down, or anterior/posterior rocking	3
Severe undercut	5
The Aligners don't fit at all	6
Aligners are too tight or can't be removed (too retentive) . .	7
The Aligners are not retentive enough	8
Short Aligners	10
Long Aligners	10

2. Handling tooth-specific movements

Rotations of anterior teeth not occurring	11
Rotations of posterior teeth (especially premolars)	13
Incisipids not occurring	15
Residual crowding	16
Residual spaces at the end of treatment	18
Anterior teeth in or level	19
Incomplete extrusions	20
Posterior openbite occurring near end of treatment	21
Black triangles appear	22
Incomplete tip at end of treatment	23
Incomplete torque	24
Unintended intrusion is occurring of tooth that I'm trying to extrude/rotate/expand	25
Unwanted tipping/dumping during large span space closure of extraction spaces	26
Distalization/Mesialization not occurring	27
Expansion not occurring	28
Intrusion not occurring	29
Extraction site space not closing	30
Anterior or lateral openbite (rare) occurring	30

3. Ensuring Attachments fit and stay bonded

Attachments are not fitting into the Aligner attachment space	31
Attachments come debonded	32

4. Addressing Patient concerns

Patient has negative reaction to Aligner (rare)	33
TMD symptoms occurring (jaw hurts or locks—rare)	34

5. Handling lost or broken Aligners

Lost or broken Aligner	35
----------------------------------	----

6. Maintaining Aligner Aesthetics

Staining or discoloration	36
Holes or bubbles	37
Attachments on anterior teeth are not aesthetic	38

7. Retainer questions

Is the last Aligner a retainer?	39
Can I order an Invisalign retainer?	39
Do I have to use an Invisalign retainer?	39

1 Managing Aligner fit and seating

General fit issues (Aligners are not seating well, >1 mm)

PAGE 1 OF 2

If Aligner discrepancy is <1 mm, this is natural deflection that should occur so the Aligner can move the tooth. Continue treatment, continuing to monitor Aligner fit.



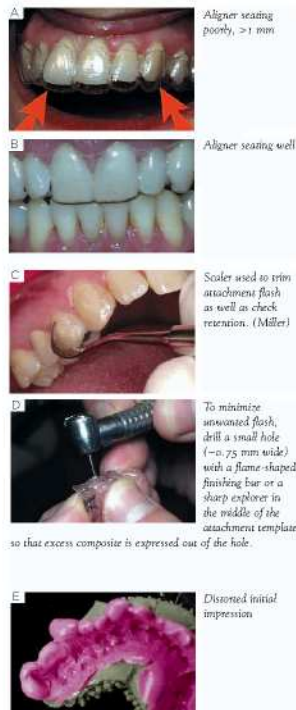

ROOT CAUSES

SOLUTIONS

REFERENCES

Attachments may have excessive flash

BEGINNING TX ONLY:
Remove excess flash and/or remove and rebond attachments with template fully seated. *see fig. C, D.*

Guide to Placing Attachments (Tips & Techniques on CEC)

Prevention Note 1.1

Distorted initial impression
see fig. E

BEGINNING TX ONLY:
Must retake impressions and re-start treatment.

PVS Impression Guides (Tips & Techniques on CEC); PVS Troubleshooting Guide (Online CEC)

Prevention Note 1.2

Tooth movements may vary among patients due to differences in bone biology and tooth morphology.

Extend wear-time of Aligner; go back one stage

Non-compliance - patient not wearing Aligners long enough for tooth to move

Extend wear-time of Aligner; go back one stage

Use the Patient Compliance Agreement

Prevention Note 1.3

PREVENTION NOTES:

1.1 Make sure attachment template is properly seated prior to bonding attachments. Try Aligner #1 to check fit, then bond attachments.

1.2 Improve quality of initial records. If third molars are present, decide whether to include in treatment or not (virtually extract or not).

1.3 Instruct Staff to thoroughly review patient compliance (>22 hrs a day); if you feel a patient is not compliant, extend wear-time of each Aligner stage. Emphasize to your patients never to dispose of their Aligners and instruct them that the Aligners should be fitting well at the end of the 2-week period.

Section continued on following page...

1 Managing Aligner fit and seating

General fit issues (Aligners are not seating well, >1 mm)

PAGE 2 OF 2

ROOT CAUSES	SOLUTIONS
Not enough space due to inadequate IPR	IPR according to patient's reproximation chart
With extraction cases, site may need adequate time to heal to obtain best fit (due to inflamed tissue)	Allow site to heal longer (make sure patient wears interim retainer)
Position of teeth affects Aligner path of insertion/removal (example: Class II Div II)	Seat Aligner starting with area of greatest crowding/undercut
Severe Undercuts	(See Severe Undercuts section, page 5)
Lack of extrusion, or unintended intrusion of one tooth	(See Incomplete Extrusions, page 19, or Unintended Intrusion, page 24)

Section continued from previous page.

1 Managing Aligner fit and seating

Aligner popping up when forced down, or anterior/posterior rocking

PAGE 1 OF 2

ROOT CAUSES		SOLUTIONS	REFERENCES
A   Trim Aligner with InstaAlign EZ-Trim trimming bur.	Potential tissue impingement; inflamed gingiva distal to the 2nd molars (typical in teens); inflamed incisal papilla Prevention Note 1.4	Relieve Aligner impingement by trimming Aligner. Use Trimming bur to adjust Aligners, see fig. A.	IPR Guides (Tips & Techniques on Online CEC); IPR Video; IPR in Clinical Update, Fall 2001
	B  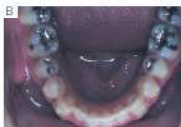 Situation where doctor took PVS impressions for a Mid-Course Correction and did not retain patient.	IPR being done is less than reproximation form indicates; therefore Aligner is smaller than actual arch dimension IPR according to patient's reproximation chart	
	C  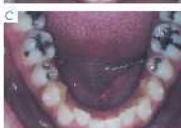 Aligners were delivered two weeks later but tooth had slipped, leading to a need to backrack in treatment.	Teeth drifted due to lack of interim retention between Pre-PVS IPR/Extraction/ PVS impression and initial Aligner delivery (common with teens) Prevention Note 1.5	
	Sub-optimal initial PVS impression Prevention Note 1.6	MUST take new impression and resubmit to Align with treatment form (Mid-Course Correction for which doctor will be charged) see fig. A-C BEGINNING TX ONLY: Must retake impressions and re-start treatment (Mid-Course Correction)	Guide to extractions (Tips & Techniques on Online CEC); IPR (Tips & Techniques on Online CEC); IPR Video; See Case Studies *Crowding 1, 2 and 3) on Online CEC PVS Impression Guides (Tips and Techniques on Online CEC); PVS Troubleshooting Guide (Online CEC)
	Short clinical crowns without undercuts	Use detail pliers for retention <i>Detail Pliers (Tips & Techniques on Online CEC)</i>	

PREVENTION NOTES:

1.4 Assess gingiva in ClinCheck vs. actual gingiva position. If a discrepancy exists, request modifications in ClinCheck.

1.5 For Pre-PVS IPR or extraction cases, retain teeth between PVS impression and initial Aligner delivery with Vacuform retainers. See Guide to Extractions and IPR information (Online CEC.)

1.6 Improve quality of initial records.

Section continued on following page...

1 Managing Aligner fit and seating

Aligner popping up when forced down, or anterior/posterior rocking

PAGE 2 OF 2



Trim Aligner with Invisalign EZ-Trim trimming Bar.

ROOT CAUSES

SOLUTIONS

Gingiva is simulated in ClinCheck and may be higher in posterior region than actual anatomy

Prevention Note 1.7

Change in patient's dental anatomy from new restorations.

Prevention Note 1.8

Teeth not intruding as indicated

Relieve Aligner pressure points by trimming Aligner with trimming bur (see tip A)

Mid-Course Correction with new impressions (fee charged)

(See Intrusion Not Occurring section, page 33.)

BEGINNING TX ONLY: Call Align Customer Support. Solution may require photos or additional clarifications.

PREVENTION NOTES:

1.7 Assess gingiva in ClinCheck vs. actual gingiva position. If a discrepancy exists, request modifications in ClinCheck.

1.8 Make sure all dental work is completed prior to beginning Invisalign treatment. Be sure dentist is aware of the consequences of any change to the dental anatomy mid-treatment.

Section continued from previous page.

1 Managing Aligner fit and seating

Severe undercut

ROOT CAUSES

Severely tipped teeth

Prevention Note 1.9

Other Root Causes:
Bridges/Pontics
Severe Recession
Flared Teeth
Periodontically
compromised teeth

SOLUTIONS

Trim away Aligner in undercut region with trimming bur so the Aligner will seat. May require doing this with subsequent Aligners until tooth position improves and Aligner can fully seat.

Trim Aligner with trimming bur; try seating Aligner from different angle

PREVENTION NOTES:

1.9 For severe undercuts, request to have Aligners trimmed at the CEJ in your treatment planning instructions to avoid having to trim every Aligner.

1 Managing Aligner fit and seating

The Aligners don't fit at all.



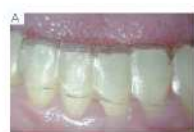

Aligner that do not fit properly



Aligner imperia

ROOT CAUSES SOLUTIONS REFERENCES

BEGINNING TX ONLY:
Check to make sure patient was given correct Aligner see fig. 8

BEGINNING TX ONLY:
Try next Aligner first (read imprint on Aligner); otherwise, call Customer Support for additional troubleshooting; may require new impressions and Mid-Course Correction

Prevention Note 1.10

Teeth drifted due to lack of interim retention between Pre-PVS IPR/Extraction and initial Aligner delivery

Prevention Note 1.11

Patient's dental anatomy changed—e.g., restorations, crowns, fillings

Prevention Note 1.12

Patient may not have received or be wearing the correct sequence of Aligners

Must retake impressions and re-start treatment (Mid-Course Correction)

Must retake impressions and re-start treatment (Mid-Course Correction)

Verify that patient was given the correct Aligners

Guide to extractions (Tips & Techniques on Online CEC); IPR (Tips & Techniques on Online CEC); IPR Video; Case Studies, (Crowding 1, 2 & 3) on Online CEC

PREVENTION NOTES:

1.10 Make sure you are taking quality initial records, particularly photos and impressions.

1.11 For Pre-PVS extraction or IPR cases, retain with vacuum retainers after taking impressions while waiting for Aligners to arrive. See Guide on Extractions and IPR information (Online CEC.)

1.12 Make sure patient gets all dental work done prior to PVS impressions.

1 Managing Aligner fit and seating

Aligners are too tight or can't be removed (too retentive)



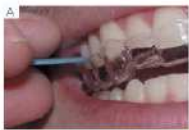

Image A: Guitar pick to aid with Aligner removal



Image B: Sectioning Aligner template to apply attachments at subsequent appointments

ROOT CAUSES

SOLUTIONS

Too many attachments

Consider having patient rinse mouth first with warm water before removing Aligner

Consider not bonding all attachments at first Aligner delivery. Section attachment template into tooth-specific templates, or use the current Aligner as a template (NOTE: current Aligner may be rigid/retentive) and apply attachments at subsequent appointment *see fig. B*

Some doctors suggest patient use a guitar pick to aid in removal of the Aligner *see fig. A*

Consider having the patient move to new stages before going to bed. The initial movements are the most noticeable and can occur when the patient is asleep. He/she can sleep through the initial discomfort.

Prevention Note 1.13

Severe Undercuts

(See Undercut section, page 5)

Consider having patient rinse mouth first with warm water before removing Aligner

Some doctors suggest patient use a guitar pick to aid in removal of the Aligner *see fig. A*

Severe crowding

Some doctors suggest patient use a guitar pick to aid in removal of the Aligner *see fig. A*

PREVENTION NOTES:

1.13 Reduce the number of attachments during ClirCheck review (guideline: try to stay away from more than four attachments per arch). Consider placing attachments at stage 2. Teeth may be more mobile and Aligner will be easier to remove when attachments are placed at this time. See Attachment protocol (Tips & Techniques on Online CEC).

1 Managing Aligner fit and seating

The Aligners are not retentive enough



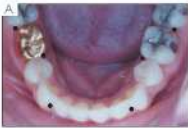

This image is from a case where composite attachments were not initially placed for appliance retention. Since the dental crowns are somewhat short (especially in the

lower right), Aligner retention is enhanced by placing pressure points in the appliance in the interproximal areas. Points that are made too deep for complete seating of the appliance can be flattened using the Enaser Pliers.



Aligner with retention dimples

ROOT CAUSES

Retention potentially due to short clinical crowns, common with teens

Prevention Note 1.14

Attachments may have come off

SOLUTIONS

Use Detail Pliers for retention see fig 4

When current stage is completed, segment Aligner as an attachment template to rebond attachments.

REFERENCES

Detail Pliers (Tips & Techniques on Online CEC)

PREVENTION NOTES:

1.14 Add extra attachments for retention when modifying ClinCheck or plan to use Detail Pliers.

1 Managing Aligner fit and seating

Short Aligners

Definition: If the Aligner trim >1 mm from FGM (free gingival margin) in more than 2 consecutive teeth...



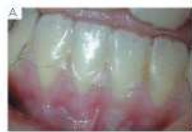

Short Aligners on lower anterior arch



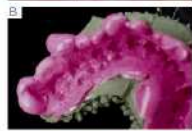

Distorted initial impression



Aligners of proper length and fit

ROOT CAUSES

SOLUTIONS

REFERENCES

Suboptimal initial impressions that did not capture full clinical crowns see Fig. 8

Prevention Note 1.15

BEGINNING TX ONLY:
Have Aligners remade by retaking impressions and send back to Align along with new photos and original Aligners that did not fit

PVS impression taking technique (Tips & Techniques on Online CEC), Photo guide (Tips & Techniques on Online CEC)

Suboptimal photos were submitted that didn't allow technician to compare clinical position of gingiva with the virtual gingiva

Prevention Note 1.16

BEGINNING TX ONLY:
Have Aligners remade by retaking impressions and send back to Align along with new photos and original Aligners that did not fit

PVS impression taking technique (Tips & Techniques on Online CEC), Photo guide (Tips & Techniques on Online CEC)

During Middle of Treatment: Improvement in gingival health may cause gingiva to shrink down during treatment which may look like Aligners are short

Prevention Note 1.17

MIDDLE TX ONLY:
Continue treatment unless movements effected, in which case Mid-Course Correction may be warranted

Aligners were trimmed too short during manufacturing (rare)

BEGINNING TX ONLY:
Call Align Customer Support; Ask for Aligners with repositioned gingival line—do not resubmit impressions—and ask for warranty replacement Aligners. Submitting photos are helpful to Align to correct the problem

During Middle of Treatment: Short Aligners caused by tooth-specific movements not occurring (When tooth does not track with the Aligner the Aligner may appear short in that area)

MIDDLE TX ONLY:
(See Tooth-Specific Movement sections [pp. 11-30] in this Guide)

PREVENTION NOTES:

1.15 Make sure you are taking quality initial records, particularly photos and impressions.

1.16 Check position of virtual gingiva in ClinCheck to ensure accuracy.

1.17 Consider chlorhexidine gluconate rinse for one week prior to Invisalign PVS impressions to reduce any effects of gingivitis.

1 Managing Aligner fit and seating

Long Aligners



A Trim Aligner with Invisalign EZ-Trim trimming Bar.



B EZ-Trim polishing wheel

ROOT CAUSES

Suboptimal initial impression. Technician had to guess location of gingival line during Aligner manufacture

SOLUTIONS

Trim and polish Aligners see eg. A & B

BEGINNING TX ONLY:
If all Aligners affected, send Aligners back to Align with photos of problem areas to have Aligners remade (warranty Aligner)

2 Handling tooth-specific movements

Rotations of anterior teeth not occurring

PAGE 1 OF 2



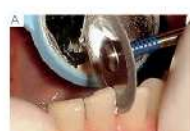

Mouth mirror to protect the tongue. Single-sided disk is spinning labially towards the mirror at very low RPMs. (Womack)



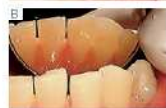

Smooth parallel line without subgingival ledges is the goal. (Womack)



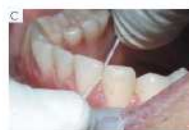

Monitor with floss to ensure contacts are not binding.



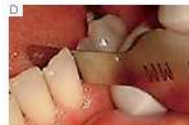

Thickness gauge to verify the amount removed in .1 mm increments. (Womack)



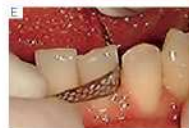

Using diamond strips to round out line angles and create natural-looking dental anatomy. (Womack)

ROOT CAUSES

SOLUTIONS

REFERENCES

Not enough time for movement to be expressed

Extend wear time of Aligner stage; ensure contacts are not binding on teeth that are trying to rotate

Use Invisalign Detail Pliers to assist with minor movements

During Case Refinement ask for Overcorrection (see Align's Overcorrection policy, p. 12)

Prevention Note 2.0

Lack of overjet; teeth have no place to move without interference from the opposing arch

Move teeth from opposing arch out of the way

IPR Guides (Tips & Techniques on Online CEC; IPR Video; IPR in Clinical Update, Fall 2001)

Prevention Note 2.1

Not enough space for teeth to move due to lack of IPR

Complete the amount of IPR prescribed; extend Aligner wear with current Aligner (maybe backtrack 1-2 Aligners); continue treatment (see Fig. A,B)

IPR Guides (Tips & Techniques on Online CEC; IPR Video; IPR in Clinical Update, Fall 2001)

Prevention Note 2.0

Not enough space for teeth to move due to tight contacts

Monitor contacts with unwaxed floss during treatment whether IPR prescribed or not—if contacts are tight, lightly loosen contacts with a fine diamond strip; verify treatment progress with corresponding ClinCheck stage (see Fig. C,D,E)

Use Invisalign Detail or Eraser Pliers to assist with minor movements

Prevention Note 2.0

IPR Guides (Tips & Techniques on Online CEC); IPR Video; IPR in Clinical Update, Fall 2001

IPR Guides (Tips & Techniques on Online CEC); IPR Video; IPR in Clinical Update, Fall 2001

PREVENTION NOTES:

2.0 Always monitor contacts with unwaxed floss during treatment whether IPR was prescribed or not. If contacts are tight, loosen contacts with a fine diamond strip; verify treatment progress with corresponding ClinCheck stage; if anticipating >3 mm of IPR then consider doing IPR prior to PVS Impressions (esp. if IPR is in the posterior area); check repro-imation form during treatment and keep track of amount of IPR during treatment.

2.1 In Treatment Plan and ClinCheck review, pro-cline uppers; consider IPR on lowers to make space for retraction of anteriors.

2.2 Consider adding attachments during ClinCheck to assist with rotations [See Attachment Protocol on Online CEC to see options you may request, including size, shape, location of attachment]. NOTE: If you change/add an attachment during treatment, you should section the attachment template into a tooth-specific template, or use the current Aligner as a template. If you use the current Aligner as a template, note that the Aligners will be 1 stage off in relation to the attachments.

Section continued on following page...

2 Handling tooth-specific movements

Rotations of anterior teeth not occurring

PAGE 2 OF 2

ROOT CAUSES

SOLUTIONS

If the tooth did not extrude, the Aligner may have failed to "grab" the tooth, leaving less surface contact area to rotate the tooth (common with upper lateral incisors)

Rotate teeth as a separate step from extrusion

Attachments are not engaged

Ensure there are no interproximal space constraints and reference the Attachments section, pp. 31-32

Prevention Note 2.2 see page 16

The surface contact of the Aligner against the tooth is small (i.e., peg lateral)

Extend wear time of Aligner stage

Add an attachment during Case Refinement to enhance the undercut

During Case Refinement ask for Overcorrection (Be specific about tooth and magnitude of Overcorrection: see Align's Overcorrection policy at right)

Align Technology, Inc. Note on Overcorrection:

Align recommends overcorrection for all case refinement orders at or near the end of treatment. Align does not recommend building overcorrection into Prescription & Diagnosis Forms at the start of treatment. At the beginning of treatment, it's nearly impossible to predict the direction and magnitude of overcorrection that may be required at the end of treatment. In fact, a clinical study indicated that the incidence of Refinement does not decrease with the incorporation of overcorrection at the beginning of treatment. If anything, overcorrection may delay the onset of treatment because of confusion from the appearance of ClinCheck, and may also extend overall treatment time because of its unpredictable outcome. Overcorrection makes more sense near the end of treatment when the specific movements needed are clearly identified. The clinician can then communicate through case refinement which teeth to overcorrect, how much, and in which direction. With the Invisalign Detail Pliers, minor movements may even be corrected without resorting to case refinement.

Requests for overcorrection at the outset of treatment will still be honored if the instructions are specific. The initial prescription form must specify which teeth need overcorrection, what magnitude (degrees or mm), and in which direction. This should ensure greater predictability with treatment outcome, improve the overall appearance of ClinCheck set-ups, and avoid delays in order processing. ClinCheck versions 1.7 and above have a "View Overcorrection" checkbox which enables clinicians to view the overcorrection stages so that the last stage shows the optimal set-up, rather than the overcorrected position.

Section continued from previous page.

2 Handling tooth-specific movements

Rotations of posterior teeth (especially premolars/bicuspids) not occurring PAGE 1 OF 2

	ROOT CAUSES	SOLUTIONS	REFERENCES
 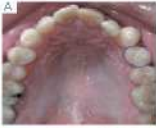 Before rotation	Not enough time for movement to be expressed due to variation in bone biology or tooth morphology Prevention Note 2.3	Extend wear time of Aligner stage; and ensure contacts are not binding on teeth that are to rotate	IPR Guides (Tips & Techniques on Online CEC); IPR Video; IPR in Clinical Update, Fall 2001
 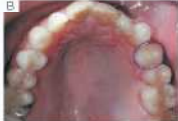 After rotation	Not enough space due to inadequate IPR Prevention Note 2.3	Do the amount of IPR prescribed; extend Aligner wear with current Aligner (maybe backtrack 1-2 aligners); continue treatment see fig. 4.8	IPR Guides (Tips & Techniques on Online CEC); IPR Video; IPR in Clinical Update, Fall 2001
 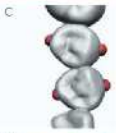 Prevention solution of buccal-lingual attachments	Not enough space due to tight contacts Prevention Note 2.3	Monitor contacts with unwaxed floss during treatment whether IPR prescribed or not—if contacts are tight, lightly loosen contacts with a fine diamond strip; verify treatment progress with corresponding ClinCheck stage	IPR Guides (Tips & Techniques on Online CEC); IPR Video; IPR in Clinical Update, Fall 2001
 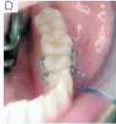 Using sectional to correct rotation first, before sending PVS impressions	Inadequate undercuts for the Aligner to grab tooth properly, even with attachments Prevention Note 2.4	Auxiliary Treatment: Button interarch elastic—and make sure there is no contact binding see p. 24, fig. A.2.D.E	Brackets/sectional wires see fig. D Rotation (Tips & Techniques on CEC)

PREVENTION NOTES:

2.3 Monitor contacts with unwaxed floss during treatment whether IPR prescribed or not—if contacts are tight, lightly loosen contacts with a fine diamond strip; verify treatment progress with corresponding ClinCheck stage; if anticipating > 3 mm of IPR then consider doing IPR prior to PVS Impressions (especially if IPR is in the posterior area); check reproximation form during treatment and keep records of amount of IPR during treatment.

2.4 Rotate tooth prior to beginning treatment with other appliances, such as sectionals. When reviewing ClinCheck, make sure that the tooth has room to rotate, either through space or planned IPR (space on each side of tooth). Consider adding buccal and lingual attachments or other attachments during ClinCheck to aid with rotations, but be careful about over-retentive Aligners if there are too many buccal/lingual attachments (See Attachment Protocol on Online CEC). (see fig. C)

2.5 Consider adding attachments during ClinCheck to assist with rotations (See Attachment Protocol on Online CEC to see options you may request, including size, shape, location of attachment). NOTE: If you change/add an attachment during treatment, you should section the attachment template into a tooth-specific template, or use the current Aligner as a template. If you use the current Aligner as a template, note that the Aligners will be 1 stage off in relation to the attachments.

Section continued on following page...

2 Handling tooth-specific movements

Rotations of posterior teeth (especially premolars/bicuspid) not occurring **PAGE 2 OF 2**

ROOT CAUSES	SOLUTIONS	REFERENCES	
Attachments are not engaged	Ensure there are no interproximal space constraints and reference the Attachments section (pp. 31-32) of this Guide	Attachment Protocol (Tips & Techniques to be on Online CEC)	
The surface contact of the Aligner against the tooth is small (i.e., peg lateral)	Extend wear time of Aligner stage	Add an attachment during Case Refinement to enhance the undercut	During Case Refinement ask for Overcorrection (Be specific about tooth and magnitude of Overcorrection: see Align's Overcorrection policy, p. 12)
Prevention Note 2.5 see page 18			

Section continued from previous page.

2 Handling tooth-specific movements

Residual crowding



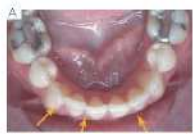

Example before



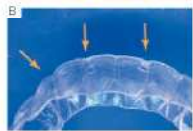

Adjustment (Canine adjustment to Aligner was added after photo was taken.)



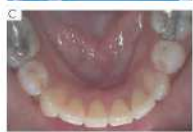

Example After



Overcorrection Aligners, indicated with a "+"

ROOT CAUSES

Aligner lag, or not enough time for movement to be expressed due to variation in bone biology or tooth morphology

SOLUTIONS

Extend wear time of Aligners or backtrack an Aligner before moving forward. Ensure contacts are not binding on teeth that are to rotate

REFERENCES

Detail Pliers (Tips & Techniques on Online CEC)

Lack of overjet: Lower crowding cannot be resolved because lower teeth are contacting upper teeth (interarch interference)

Move interference out of the way with Case Refinement Aligners

Inadequate IPR during treatment

Complete the amount of IPR prescribed and extend wear time of Aligner or backtrack an Aligner

IF AT END OF TREATMENT, during Case Refinement ask for Overcorrection see tip 2.

Use Detail Pliers to apply pressure points for additional force

Detail Pliers (Tips & Techniques on Online CEC)

Prevention Note 2.6

Contact binding (interproximal interference)

Ensure no contact binding with floss and finishing diamond strips. Extend wear time of Aligners

Use Detail Pliers to apply pressure points for additional force

IPR Guides (Tips & Techniques on Online CEC; IPR Video; IPR in Clinical Update, Fall 2001; Detail Pliers (Tips & Techniques on Online CEC)

Prevention Note 2.7

PREVENTION NOTES:

2.6 Closely track amount of IPR and monitor teeth.

2.7 Consider Pre-FVS IPR (make sure to retain teeth between taking FVS impressions and initial Aligner delivery).

2 Handling tooth-specific movements

Residual spaces at the end of treatment

PAGE 1 OF 2



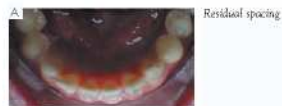

Residual spacing



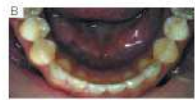

Spaces closed



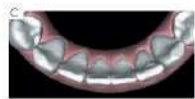

In this case, space closure was over-corrected (virtual c-chain).



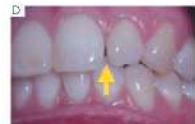

Residual spacing



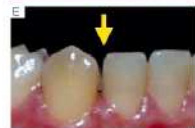

Residual spacing

ROOT CAUSES

SOLUTIONS

REFERENCES

Aligner lag, or not enough time for movement to be expressed due to variation in bone biology or tooth morphology

Extend wear time of Aligners.

Case Refinement (build in overcorrection—virtual C-Chain) Be specific about tooth and magnitude of Overcorrection. (See Align's Overcorrection policy, p. 12.)
see pg. A, B, C

Detail Pliers to retract no more than 0.5 mm per tooth

Hawley retainer (relieve lingual acrylic)

Positioner

IPR Guides (Tips & Techniques on Online CEC), IPR Video, IPR in Clinical Update, Fall 2001

Prevention Note 2.8

Excessive IPR

Case Refinement (build in overcorrection—virtual C-Chain) Be specific about tooth and magnitude of Overcorrection. (See Align's Overcorrection policy, p. 12.)
see pg. A, B, C

Detail Pliers to retract no more than 0.5 mm per tooth

Hawley retainer (relieve lingual acrylic)

Positioner

Detail Pliers (Tips & Techniques on Online CEC)

No space to retract the teeth due to lack of overjet/ Tooth size discrepancy

Leave space for restoration

IPR opposite arch to close the spaces with Case Refinement

Order Refinement Aligners to overcorrect intrusion to allow overjet for retraction

PREVENTION NOTES:

2.8 Using highest detail setting in ClinCheck, review setup for spaces

Section continued on following page...

2 Handling tooth-specific movements

Residual spaces at the end of treatment

PAGE 2 OF 2



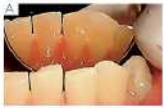

Smooth parallel lines without subgingival ledges is the goal. (Wornack)

ROOT CAUSES

SOLUTIONS

No space to retract teeth due to deepbite

Intrude upper or lower incisors to openbite then close spaces (Mid-Course Correction)

Subgingival IPR ledge makes contacts appear open.

Remove ledge with IPR, close space with any of the above solutions listed under "Aligner lag" (p. 16)
see fig. A

Space may have been present in ClinCheck

Close space with any of the solutions listed in the "Aligner lag" row of the previous page

Prevention Note 2.8 see page 27

Section continued from previous page.

2 Handling tooth-specific movements

Anterior teeth not level



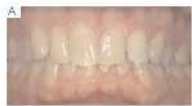

Initial photo: Class I, mild upper, moderate lower crowding, deep bite, dark teeth.



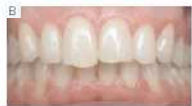

After 31 upper, 20 lower Aligners: Mild rotations/in-out discrepancies in lower anterior are still needed, but most noticeable is the 2 mm discrepancy in central incisor crown length, as well as the incisal edge irregularity. The teeth are lighter from tooth whitening during Invisalign treatment.



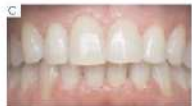

After esthetic adjustments were made: Right central and left lateral edges were shortened for improved symmetry. Refinement impressions were taken after the esthetic adjustments were made. The patient is finishing 5 upper and lower refinement Aligners. #5 will be shortened even more or #9 incisal edge built up, depending on the refinement outcome. The patient can also benefit from slight gingival recontouring around #9.

ROOT CAUSES

Extrusion not occurring:
See sections on Extrusions
(p. 24) and Intrusions (p. 33)

Prevention Note 2.9

SOLUTIONS

Aesthetic leveling
based on clinician's
judgement (build up
a tooth or aesthetically
level it)
see fig. A, B, C

Case Refinement
or Mid-Course
Correction to
request leveling

Tooth crowns are different
lengths

Prevention Note 2.9

Reshape or build up
to even teeth
see fig. C

PREVENTION NOTES:

2.9 Where possible intrude teeth rather than extrude teeth when leveling (extrusion is a less predictable movement).

2 Handling tooth-specific movements

Incomplete extrusions



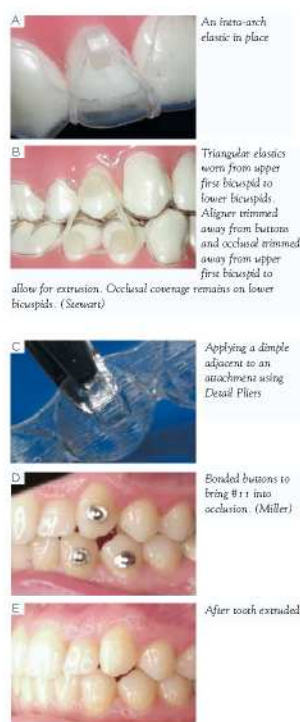

ROOT CAUSES

SOLUTIONS

REFERENCES

Absolute extrusion was programmed (less predictable than relative extrusion).

Prevention Note 2.10

Auxiliary Treatment: Button—interarch or intra-arch elastic—and make sure there is no contact binding *see fig. A,B,D,E*

Sectionals (brackets and wires)

Extrusions (Tips & Techniques on Online CEC); Buttons; Button Kit

Insufficient undercut for Aligner to grab tooth

Prevention Note 2.10

Auxiliary Treatment: Button—interarch or intra-arch elastic—and make sure there is no contact binding *see fig. A,B,D,E*

Sectionals (brackets and wires)

Extrusions (Tips & Techniques on Online CEC); Buttons; Button Kit

Attachments not engaging, or attachment ineffective

Prevention Note 2.11

Remove attachments and use Auxiliary Treatment: Button—interarch or intra-arch elastic—make sure there is no contact binding *see fig. A,B,D,E*

Consider using Detail Pliers to assist with extrusion by placing dimples directly gingival to the attachment. *see fig. C*

Ensure there are no interproximal space constraints and reference the Attachments section, pp. 31-32.

Extrusions (Tips & Techniques on Online CEC); Buttons; Button Kit; Pliers (Tips & Techniques on Online CEC)

Insufficient coverage area of the isolated tooth (short Aligner around tooth)

Auxiliary Treatment: Button—interarch or intra-arch elastic—and make sure there is no contact binding *see fig. A,B,D,E*

Sectionals (brackets and wires)

Extrusions (Tips & Techniques on Online CEC); Buttons; Button Kit

Lack of space (interproximal interference)

Always monitor contacts with unwaxed floss during treatment. If IPR is prescribed, check reproximation form and track amount of IPR done. If IPR is not prescribed, continue to check if contacts are tight, loosen contacts with a fine diamond strip; extend Aligner wear with current Aligner (maybe backtrack 1-2 aligners); verify treatment progress with corresponding ClinCheck stage

Auxiliary Treatment: Button—interarch or intra-arch elastic—and make sure there is no contact binding *see fig. A,B,D,E*

PREVENTION NOTES:

2.10 Program more predictable movements in ClinCheck (intrusion and relative extrusion); if doing less predictable movements, program them at the end of treatment (i.e., absolute extrusion); attachments are placed for 2-3 anterior intrusions but not automatically placed for extrusion of posterior teeth—request if desired (see Attachment Protocol on Online CEC).

2.11 Attachments for anterior extrusions are automatically placed for extrusions >1 mm. Posterior extrusion >1 mm must be requested by doctor.

IPR Guides (Tips & Techniques on Online CEC); IPR Video, IPR in Clinical Update, Fall 2001

2 Handling tooth-specific movements

Posterior openbite occurring near end of treatment

		ROOT CAUSES	SOLUTIONS	REFERENCES
 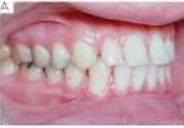 A	CASE ONE: Anterior interference can lead to...	Anterior interference/insufficient leveling <i>see fig. A, B</i>	Case Refinement to relieve anterior interference by additional leveling (intrusion of upper and/or lower incisors) Case Refinement to relieve anterior interference by moving uppers forward, lowers back. IPR may be needed. Anterior occlusal equilibration	
	 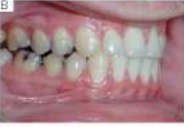 B	Transient posterior interference/intrusion	Cut out premolar/molar region of Aligners; allows for settling in posterior (Watch for rotation relapse of posterior teeth if they are not covered) <i>see fig. C, D</i> Deliver non-occlusal coverage retainers (i.e. Hawley Retainers/ circumferential retainer/wrap-around retainer) Do nothing—may naturally settle after treatment Auxiliary Treatment: Buttons - extrusion (interarch) - to extrude and close the posterior open-bite	Extrusion (see Tips & Techniques on Online CEC)
 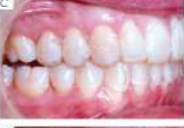 C	CASE TWO: Aligners trimmed distal to second premolar to allow passive eruption (settling).	Bowing of arch due to insufficient IPR (Unwanted intrusion)	(See "Unintended Intrusion" section, p. 24)	
 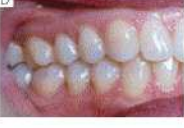 D	Sealed occlusion (Boyd)	Posterior buccal tipping instead of bodily expansion	Provide buccal root torque via fixed appliances	
		Prevention Note 2.12		

PREVENTION NOTES:

2.12 Expansion via buccal segment uprighting is more likely to be successful than bodily expansion of the entire segment

2 Handling tooth-specific movements

Black triangles appear



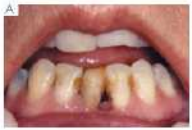

Black triangle

ROOT CAUSES

Due to shape of teeth, position of teeth, or lack of papilla once teeth are aligned

Prevention Note 2.13

Unwanted tip between two teeth causing contact point to be occlusal

SOLUTIONS

Perform IPR and move contact point gingivally and then close the space with Case Refinement or Detail Pliers

Consider additional IPR to move contact gingivally

Upright the teeth with sectionals/ fixed appliances or Case Refinement with attachments

Restorative dentistry

PREVENTION NOTES:

2.13 Review ClinCheck carefully for black triangles, although note that ClinCheck is not always 100% indicative of eventual treatment outcomes and simulated gingiva in ClinCheck may not always accurately represent the patient's gingiva. Review patient's initial condition to assess for potential black triangles at the end of treatment.

2 Handling tooth-specific movements

Incomplete tip at end of treatment



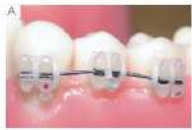

Sectional fixed appliances may be used to correct severe rotations, extrusions and tips not easily achieved by Aligners alone. This can be done discretely prior to taking initial PVS impressions, or after Aligner treatment is complete.

ROOT CAUSES

Aligners switched too fast to allow for root translation

Prevention Note 2.14

SOLUTIONS

Extend wear time of each Aligner before advancing to the next stage

Insufficient undercut area for Aligner to grab the tooth

Prevention Note 2.14

Sectional brackets and wires *see Fig. A*

Add attachments in Case Refinement as close to center of rotation of tooth as possible to upright the teeth

Use Detail Pliers near mesial/distal line angles to enhance desired pressure

REFERENCES

Attachment Protocol (Tips & Techniques on Online CEC)

PREVENTION NOTES:

2.14 Request rectangular Attachments. Extend wear time. Ensure amount of tip you want is expressed in ClinCheck.

2 Handling tooth-specific movements

Incomplete torque



Typical lower incisor extraction case; rectangular attachment



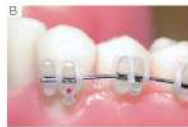

Sectional fixed appliances may be used to correct severe rotations, extrusions and tips not easily achieved by Aligner alone. This can be done discretely prior to taking initial PVS impressions, or after Aligner treatment is complete.

ROOT CAUSES

SOLUTIONS

REFERENCES

Insufficient undercut area for Aligner to grab the tooth

Add attachments in Case Refinement

Sectional or fixed appliances *see fig. B*

Prevention Note 2.15

Insufficient wear time of Aligner to allow torque to be expressed (i.e., buccal root torque of anteriors)

Extend wear time of Aligner

Root torque less predictable

Overcorrect root torque at Case Refinement

Skeletal component of expansion

Prevention Note 2.16

Attachment Protocol (Tips & Techniques on Online CEC)

PREVENTION NOTES:

2.15 Request attachments in ClinCheck for additional undercut.

2.16 Expansion via buccal segment uprighting is more likely to be successful than bodily expansion of the entire segment

2 Handling tooth-specific movements

Unintended intrusion is occurring of tooth that I'm trying to extrude/rotate/expand



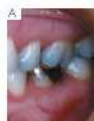

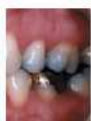

Unexpected intrusion

ROOT CAUSES

Inadequate IPR, causing Aligner to squeeze tooth apically

SOLUTIONS

Monitor contact; if tight, lightly loosen contact with fine diamond strip; use auxiliary treatment to get tooth back on track

Buttons/elastics

Sectional fixed appliances

REFERENCES

IPR Guides (Tips & Techniques on Online CECI); IPR Video; IPR in Clinical Update, Fall 2001

PREVENTION NOTES:

2.18 Make sure sufficient interproximal space is present during rotations and extrusions; Stage less predictable movements towards the end of treatment.

2 Handling tooth-specific movements

Unwanted tipping/dumping during large span space closure of extraction spaces

ROOT CAUSES

Space too large (e.g., bicuspid extraction)—less predictable movement of Aligners

Prevention Note 2.19

SOLUTIONS

Extend wear time of Aligner to allow tooth movements to fully express

Consider combining with restorative dentistry and not trying to close all spaces orthodontically

Mid-Course Correction if off-track. Submit new PVS impression to Align.

Consider other appliances: Sectionals, Power arms

Consider virtual gable bend programmed in ClinCheck.

Combination Treatment: Aligners plus sectionals or fixed appliances

PREVENTION NOTES:

2.19 Choose extraction cases where the roots are positioned in your favor; request rectangular attachments on teeth adjacent to the extraction site and plan to extend the wear time of the Aligners per stage; combination treatment—use Aligners until unwanted crown dumping/tipping occurs then switch to sectionals or fixed appliances. Place vertical rectangular attachments to help prevent unwanted tipping.

2 Handling tooth-specific movements

Distalization/Mesialization not occurring



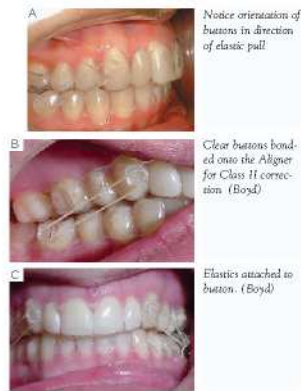

ROOT CAUSES

Aligners can be less predictable distalizing teeth depending on bone biology and tooth morphology (>2 mm less predictable)

Prevention Note 2.20

SOLUTIONS

Backup anchorage with elastics.
NOTE: Aligner may become less retentive with prolonged elastic wear, so add pressure points with Detail Pliers for retention.

REFERENCES

Interarch Guide
(Tips & Techniques on Online CEC)

Fixed appliances

Interarch Guide
(Tips & Techniques on Online CEC)

PREVENTION NOTES:

2.20 If you anticipate using elastics during treatment, the Aligner may become less retentive so add attachments for retention in your ClinCheck; do distalization/mesialization before Invisalign treatment with a fixed or removable distalization appliance; hold with retention prior to Aligners arriving.

2 Handling tooth-specific movements

Expansion not occurring

ROOT CAUSES

Excessive expansion by bodily movements rather than buccal uprighting

Prevention Notes 2.21 and 2.22

SOLUTIONS

Mid-Course Correction; Fixed Appliances

Excessive skeletal component to the expansion for a dental movement appliance

Prevention Note 2.23

Consider treating in combination with Aligners and fixed appliances/surgery

REFERENCES

In & Out (Tips & Techniques on Online CEC)

PREVENTION NOTES:

2.21 In Treatment Planning/ClinCheck, expansion via buccal uprighting is more predictable than bodily movement.

2.22 Consider expanding posterior segment (4-7) as one unit first vs. individual teeth.

2.23 Consider combination pre-treatment with expanders (see Online CEC article Hickory WB. *Combination Treatment to Meet Market Demands: Pre-Invisalign Combination Treatment, Part 1: Intrusion. Praxis, excellence in orthodontic management. June/July 2002; 11-13*) or surgical expansion. Consider modifying treatment goals if skeletal component to expansion and the patient is unwilling to correct through surgery.

2 Handling tooth-specific movements

Intrusion not occurring



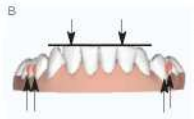

Align will automatically place attachments for anterior intrusions greater than ~0.50 mm.

ROOT CAUSES

Attachments may have come off or may have become worn down

Prevention Note 2.24

Lack of anchorage on adjacent teeth with Aligners not grabbing attachments

Prevention Note 2.25

Inadequate interproximal space for intrusion

SOLUTIONS

Rebond attachment using sectioned template or current Aligner. (see Attachments section, pp. 31-32.)

Mid-Course Correction (remove any old attachments prior to new PVS impressions)

Always monitor contacts with unwaxed floss during treatment. If IPR is prescribed, check reproximation form and track amount of IPR done. If IPR is not prescribed, continue to check if contacts are tight, loosen contacts with a fine diamond strip; extend Aligner wear with current Aligner (maybe backtrack 1-2 aligners); verify treatment progress with corresponding ClinCheck stage

REFERENCES

Guide to Placing Attachments (Tips & Techniques on Online CEC)

IPR Guides (Tips & Techniques on Online CEC), IPR Video; IPR in Clinical Update, Fall 2007

PREVENTION NOTES:

2.24 When reviewing ClinCheck, check intrusive movement—is it isolated or in combination with tipping or torquing movement. Try to isolate intrusion. Separate movements in ClinCheck. If a lot of intrusion is being done, consider intruding 2-3 first, then intruding the cuspids rather than all at once. Place attachment adjacent to the tooth needing to be intruded in ClinCheck.

2.25 Intrusion of upright teeth is more biomechanically advantageous than intrusion of flared teeth.

2 Handling tooth-specific movements

Extraction site space not closing

ROOT CAUSES

Pontic material preventing adjacent teeth from moving

SOLUTIONS

Make sure to leave space mesial/distal on each side on pontic (suggested rule of thumb: toothpick size space on each side)

REFERENCES

Align Pontic Kit, Guide to Extractions (on Online CEC)

2 Handling tooth-specific movements

Anterior or lateral openbite (rare) occurring

ROOT CAUSES

Terminal molar (i.e., 2nd or 3rd molar) supereruption due to non-occlusal coverage of terminal molar (doctor would have to cut Aligner at terminal molar with no coverage on that tooth for this to occur or missed capturing the molar in the initial PVS impression)

Prevention Note 2.26

SOLUTIONS

Occlusal equilibration

Fixed appliances to extrude teeth or intrude terminal molar

REFERENCES

IPR Guides (Tips & Techniques on Online CEC); IPR Video; IPR in Clinical Update, Fall 2001

PREVENTION NOTES:

2.26 If trimming Aligners at terminal molar, ensure at least mesial half of tooth is covered to prevent supereruption.

2.27 Make sure terminal molar (2nd or 3rd molar) are included in the impression. Decide what will be done with third molars before ClinCheck (i.e., virtually extract 3rd molars or include in Aligner coverage).

3 Ensuring Attachments fit and stay bonded

Attachments are not fitting into the Aligner attachment space



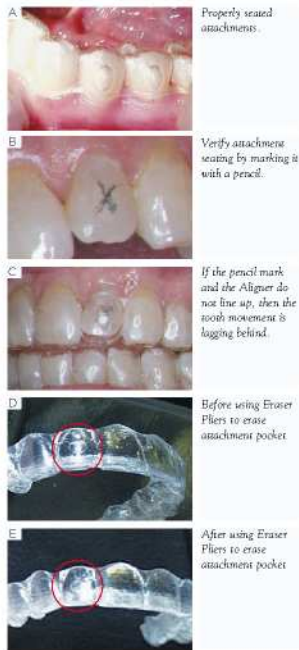

ROOT CAUSES

Tooth movement not occurring due to bone biology, Aligner lag, or excessive speed of movements

SOLUTIONS

Back up an Aligner to try to reengage attachment into pocket. If they don't reengage, see the solutions to the right...

Remove attachment and use sectioned attachment template to rebond attachments; or use current Aligner as an attachment template, but be aware that you will be one stage off

Remove attachment and continue treatment without attachments if possible. If attachment pocket in Aligner affects patient aesthetics erase it with the Eraser pliers (NOTE: this may distort the Aligner) *see Fig. D, E*

If attachments are necessary to achieve original treatment goals, then use Mid-Course Correction for new Aligners

Gingiva is simulated in gingiva—if Aligner is trimmed short then attachment will not be fully covered and therefore not fully engaged

(See Short Aligners section, p. 9)

Prevention Note 3.0

REFERENCES

Guide to Placing attachments (Tips & Techniques on Online CEC)

PREVENTION NOTES:

3.0 Make sure attachment is fully covered by Aligner—during ClinCheck modification, request attachment is placed at least 2 mm away from the gingival ledge of the Aligner.

3.1 Educate the patient to mark the attachment with a pencil or wax pencil and to check to make sure the attachments are engaged. (See Fig. B, C)

3 Ensuring Attachments fit and stay bonded

Attachments come debonded



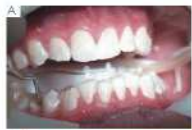

Section attachment template and reuse it on current tooth to bond attachment.



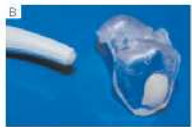

Sectioning Aligner template to apply attachments or subsequent appointments

ROOT CAUSES

SOLUTIONS

REFERENCES

Contaminated bond surfaces

Replace under better isolation

Prevention Note 3.2

Attachment broken from use

Section attachment template and reuse it on current tooth to bond attachment see fig. A, B

Use previous Aligner, if present, or current Aligner as an attachment template

Prevention Note 3.3

Attachments worn down from wear

Remove and replace attachment with higher-fill composite

Prevention Note 3.3

Occlusal interference, causing patient to shear off attachment

Adjust attachment with trimming bur to relieve

Prevention Note 3.4

Attachments don't bond well to restorations

Guide to Placing Attachments (Tips & Techniques on Online CEC)

PREVENTION NOTES:

3.2 Bonding to porcelain or gold may be difficult. Check ClinCheck to see if teeth with crowns or veneers have attachments and plan accordingly. Treatment goals may require alteration if attachments are not bonded to crowns.

3.3 Don't smooth off edges of rectangular attachments.

3.4 Attachment repositioning can be requested during ClinCheck modification.

Align Technology, Inc. Note on Attachments:

Not all types of attachments are placed automatically by default (please reference the Attachment Protocol document) because we are still researching the data that will help determine if and when certain attachments are indispensable for certain movements to occur, or to prevent unwanted results from developing. Until further data is available, aside from the current default attachments, the decision whether attachments are necessary, what type and where to put them, is up to the treating clinician. Align will make suggestions if it is requested from us, but please be aware that further clinical data is still required on this issue. Align and several universities are currently researching this area of the treatment. (See Attachment Protocol on Online CEC)

4 Addressing patient concerns

Patient has negative reaction to Aligner (rare)

ROOT CAUSES	SOLUTIONS
Sensitivity to Aligner material Prevention Note 4.0	Call Align Customer Support to report problem.

PREVENTION NOTES:

4.0 Check if patient has history of allergy to plastics. Rule out latex allergy, especially when delivering Aligners using latex gloves.

4 Addressing patient concerns

TMD symptoms occurring (jaw hurts or locks—rare)

ROOT CAUSES	SOLUTIONS
Material thickness; jaw clenching while sleeping Prevention Note 4.1	Trim occlusal/distal-most portion of Aligner Don't wear Aligners while asleep; extend wear time to 3 weeks to compensate for lost time
Anterior tooth interference Prevention Note 4.0	(See Posterior Openbite section, p. 20)
Supereruption of terminal molar Prevention Note 4.0	(See Anterior or Lateral Openbite section, p. 30)
Underlying/masked symptoms manifesting as a result of splint effect from Aligners	Stop treatment. Re-diagnose or treat one arch at a time. Discontinue elastic use, if any

PREVENTION NOTES:

4.1 Diagnose for underlying TMD symptoms or history of TMJ problems prior to starting treatment. If in doubt, consider making a vacuum retainer as a starter appliance before committing to Invisalign treatment.

5 Handling lost or broken Aligners

Lost or broken Aligner

ROOT CAUSES

If <7 days into current stage

SOLUTIONS

Try moving to next Aligner stage; Retain with Previous Stage; Reorder lost stage (if broken, a warranty Aligner will be available at no charge if broken Aligner is returned to Align).

If >7 days into current stage

Try to move to next stage.

Prevention Note 5.0

PREVENTION NOTES:

5.0 Have patients keep previous (old) Aligners for retention and backtracking.

6 Maintaining Aligner aesthetics

Staining or discoloration



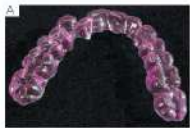

A The pink discoloration reflects plaque and stain buildup. This patient cleaned his Aligners daily for a week using denture tablets.



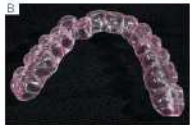

B Same patient, different week, using a toothbrush.



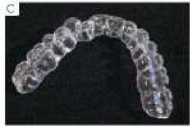

C Same patient, different week, using the Invisalign Cleaning System.

ROOT CAUSES

Patient drinking tea, coffee, soda, wine, smoking with Aligners on.

Prevention Note 6.0

SOLUTIONS

Instruct Patient to remove Aligners when drinking/smoking/eating. Instruct Patient on cleaning: use the Invisalign Cleaning System.

REFERENCES

Instructions for Use in Patient Starter Kit; Cleaning Kit

PREVENTION NOTES:

6.0 Have Staff instruct patient at outset of treatment on cleaning care and use of the Invisalign Cleaning System and crystals.

6 Maintaining Aligner aesthetics

Holes or bubbles

ROOT CAUSES	SOLUTIONS
Potential issue in manufacturing, packaging, or damage during shipment (rare)	Call Align Customer Support for warranty replacement Aligner(s)

6 Maintaining Aligner aesthetics

Attachments on anterior teeth are not aesthetic



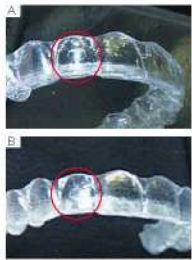

Before using Eraser Pliers to erase attachment pocket

After using Eraser Pliers to erase attachment pocket

ROOT CAUSES

Attachments on anterior teeth

Prevention Note 6.1

SOLUTIONS

Remove attachments and do a Mid-Course Correction for new Aligners without attachment spaces (fee involved)

Use Eraser Pliers to "erase" attachments until needed; may distort Aligner (see fig. A, B)

References

Attachments Protocol, Guide to Placing Attachments (Tips & Techniques on Online CEC)

PREVENTION NOTES:

6.1 Save requests for less aesthetic attachments until Case Refinement or consider placing attachment on the lingual surface.

7 Retainer questions

Frequently asked questions and answers

QUESTIONS	ANSWERS	REFERENCES
Is the last Aligner a retainer?	No. The Aligner material is not durable for long-term retention. Invisalign retainers are made from more durable material.	Retainer Information sheet on Online CEC
Can I order an Invisalign Retainer?	If you are satisfied with the final position of the teeth, match the teeth to stage of ClinCheck (initial or case refinement ClinCheck) and order retainer from Align for that particular stage. Use the Retainer Order form.	
Do I have to use an Invisalign Retainer?	No. You can use any retainer—fixed or removable. Retention is left up to the doctor and patient preferences.	

NOTES:

7.0 Align does not accept study models or additional impressions to make retainers (Retainers only created from initial or case refinement ClinCheck).

7.1 Retention should be planned and discussed with the patient prior to the beginning of treatment.

Glossary

This glossary is intended to be used as a tool for the dental professional as they learn about the Invisalign® treatment modality. It is not designed to be an all-inclusive orthodontic glossary, but to serve as reference to commonly used Invisalign terms.

Terms denoted with a (*) refer to either an Invisalign specific term, or a definition that differs slightly from the accepted orthodontic definition.

Absolute Extrusion True vertical movement along the long axis of the tooth.

Anchorage Resistance to displacement. The Invisalign system allows for intra-arch anchorage by isolating selected teeth to be moved.

Angle's Classification A classification system based on the relationship of the permanent maxillary first molars and Occlusion cuspids to the lower permanent teeth.

Angulation Mesial-distal movement of a tooth around the center of rotation.

Ankylosis Abnormal immobility, union or fusion. May occur between two bones at their articulation (i.e., TMJ) or between teeth and the alveolar bone. Dental ankylosis prevents both eruption and orthodontic movement.

Anterior open bite No vertical overlap exists between maxillary and mandibular anterior teeth.

A-P Discrepancy Anterior Posterior Discrepancy. Also known as Sagittal Discrepancy. An evaluation of the anterior-posterior position of the jaws, and / or teeth made from a profile view.

Arch length deficiency Difference between the available and required space within an arch to align the teeth.

Attachments* Composite forms bonded onto facial or lingual surfaces of teeth using a forming template to help achieve certain types of tooth movement with the Invisalign System.

Bilateral Denoting both sides.

Biomechanics Application of physical principals such as force, resistance as it relates to biological systems.

***Bite O (Bite Zero)** The stage at which the models are virtually articulated in. Extensive measurements are taken of plaster casts to insure the occlusion as you see depicted in the ClinCheck file on the computer, match the patients actual centric occlusion.

Bodily Translation The movement of a tooth where the crown and root of the tooth move the same distance in the same direction at the same time.

Bolton Analysis A method to evaluate tooth-size discrepancies (mesio-distal crown width) between the upper and lower arches.

***Case Refinement** The term used by Align Technology to describe when additional Aligners-beyond the last stage are required to get the patient closer to the desired treatment goal as established at the start of treatment. Case refinement forms are required.

Center of Rotation The point about which a tooth rotates.

Centric Relation (CR) The definition used by Align Technology: CR is the position of the teeth when the mandibular condyles are against the temporomandibular disc in the anterior and superior most portion of the glenoid fossa.

Centric The definition used by Align Technology: CO is the position of the teeth

when the teeth are in Occlusion (CO) their maximum intercuspal position, i.e. the best fit of the teeth.

Cephalometrics The scientific measurement of the bones of the cranium and face, utilizing a fixed reproducible position for lateral radiographic exposure of the skull and facial bones. Used for the evaluation of facial growth and development, including soft tissue profile.

Class I The mesiobuccal cusp of the upper first molar lies in the buccal groove of the lower first molar. The upper canine lies distal to the lower canine.

Class II The mesiobuccal cusp of the upper first molar lies mesial to the buccal groove of the lower first molar. The upper canine lies mesial to the lower canine.

Class II Division 1 Class II with increased overjet.

Class II Division 2 Class II with retroclined upper central incisors.

Class III The mesiobuccal cusp of the upper first molar lies distal to the buccal groove of the lower first molar. The upper canine lies distal to the contact point between the lower canine and first premolar.

***ClinCheck®** A computerized movie depicting the patient's teeth from beginning to final position is sent to you via the Internet and is easily viewed using Align Technology's exclusive ClinCheck software. This program allows you to visually review the projected movement as well as the final set up in three dimensions. Depending on the treatment option you select, ClinCheck may also give you the opportunity to request modifications in the treatment plan until you are satisfied with the movement staging and final outcome.

Couple Two parallel forces of equal magnitude acting in opposite directions and separated by a distance. Couples result in pure rotational movement about the center of resistance regardless of where the couple is applied on the object.

CR/CO Discrepancy When the CR bite position and the CO bite position are not coincident.

CR/CO Shift A deflection of the mandible in an anterior, posterior and / or lateral direction to centric occlusion, as a result of a premature contact occurring when the mandible is in centric relation.

Crossbite An abnormal relationship of one or more teeth to one or more teeth of the opposing arch, in the buccolingual or labiolingual direction. May be Anterior, Buccal, Lingual, Palatal, Posterior, Functional.

Buccal Crossbite A crossbite due to buccal displacement of the affected tooth or group of teeth from their ideal position relative to their antagonists.

Lingual Crossbite A crossbite mainly due to lingual displacement of the affected mandibular tooth or group of teeth from their ideal position relative to their antagonists.

Curve of Spee Curvature of the mandibular occlusal plane, from the buccal view. Ideally it should be flat to slightly concave.

Deep Bite Excessive overbite.

Distalization The movement of teeth in the distal direction.

Edge to edge occlusion An occlusion in which the anterior or posterior teeth of both jaws meet along their incisal or buccal cuspal edges. Often associated with a Class III occlusal relationship.

Glossary (cont'd)

Expansion Widening of the dental arches.

Extrusion A translational type of tooth movement parallel to the long axis of the tooth in the direction of the occlusal plane.

Finishing *see case refinement*

Force The actions of one body against another - push or pull, it has both magnitude and direction.

Headfilm A common term for cephalometric radiograph. In orthodontics lateral and frontal head films are common.

Inclination The buccal lingual movement of a tooth around the center of rotation.

***Interproximal Interference** Excessive "virtual" interproximal contacts between adjacent teeth. Clinically can result in stalled or lack of movement of teeth. May require additional interproximal reproximation.

Intrusion A translational type of tooth movement parallel to the long axis of the tooth in an apical direction.

IPR (Interproximal reduction) Interproximal reduction of enamel. Also known as reproximation, slenderizing, stripping, Air-Rotor Stripping (ARS), or recontouring. Lateral Relating to the one side or the other.

Limited Treatment Orthodontic treatment with a limited treatment objective, not involving the entire dentition. Typically addressing the patient's chief concerns or objectives.

Malocclusion Any deviation from the normal or ideal occlusion.

***Mid-Course Correction** The resubmission of a case when the clinical results have deviated from the approved course of treatment

to the point that the teeth no longer fully adapt to the Aligner. A mid-course correction is also required if the patient undergoes significant dental work such that the Aligners no longer fit. New PVS impressions and instructions regarding treatment are required. The patient should be instructed to wear the latest, best fitting Aligner to hold progress until the new Aligners arrive.

Moment A force that does not pass through the center of resistance will not produce solely linear movement and will result in some rotational movement. This rotational movement is called a moment of the force.

***Occlusal Interference** Excessive "virtual" contacts between upper and lower teeth. Often referred to clinically as premature or excessive contacts. May require occlusal equilibration.

Open Bite Form of malocclusion that may be inherited, developmental, or acquired.

Overbite Vertical overlap. The distance between the upper and lower incisal edges when the patient is in maximum intercuspitation.

Overcorrection Tooth movement beyond the ideal, final position to compensate for potential dental relapse.

Overjet The horizontal distance between upper and lower incisal edges along the occlusal plane.

Palmer Notation Numbering System The standard numbering system used by Orthodontists in the United States. The mouth is divided into four quadrants. Numbers 1 through 8 identify each tooth within the quadrant, with 1 designating centrals moving distally with third molars being "8's". When charting, the numbers sit inside an L-shaped symbol to identify the quadrant

they belong to - as you look into the patient's mouth. Primary teeth (20) follow the same format but are represented with letters "A" through "E" in each quadrant.

Posterior Open Bite No vertical contact is exhibited between maxillary and mandibular posterior teeth.

Proclination Inclination of the crown forward.

Protraction Anterior (mesial) movement of teeth, usually referring to bodily movement.

Protrusion The state of being anteriorly positioned.

PVS (aka VPS) Polyvinylsiloxane impression material.

Relapse A partial or full return of malocclusion following orthodontic treatment.

Relative Extrusion Used to describe the appearance of vertical correction by crown inclination (torque)

Reproximation *see* IPR

Retention Holding of corrected occlusion after orthodontic treatment.

Retraction Posterior (lingual) or distal movement, usually referring to the bodily movement.

Retroclination Lingual inclination or tipping of crown backward.

Rotation Spinning a tooth around the vertical axis.

Tipping *see* Angulation

TREAT* Refers to the software used at Align Technology uses internally to do "virtual" set-ups of cases.

TMJ Temporomandibular Joint

Tooth-Size Discrepancy *see* Bolton Analysis

Torque *see* Inclination Usually refers to root movement more than crown movement.

Translation *see* Bodily Translation

Transverse Discrepancy *see* Crossbite

Universal Numbering System Permanent teeth are numbered 1 to 32, starting with the upper right third molar, working around to the upper left third molar, then dropping down to the lower left third molar and working around to the lower right third molar. The 20 primary teeth are lettered, using capital letters A through T, following the same methodology as for the permanent teeth, starting with the upper right second primary molar and ending with the lower right second molar

***VIP** Stands for "Virtual Invisalign Practice." This is the name of the program that allows doctors to manage their Invisalign practices online. Within VIP you can: view all aspects of your patient's cases, including ClinCheck; order marketing materials; start a new patient using online treatment planning forms; review Invisalign "how-to" tutorials; and more.

References

Tips from Your Colleagues on Getting the Results You Want with Invisalign®

Align has compiled a range of creative tips from your peers on a variety of clinical topics. These tips may not have been tested in clinical trials, but rather are personal techniques from Invisalign-experienced colleagues. Some tips have been used on many cases and some on only a few. It is at your discretion to use them where appropriate to best to get the results you want with Invisalign.

To see full downloadable and printable copies of the in-depth Tips & Techniques guides referenced in this document, please go to the Invisalign Clinical Education Center at: www.invisaligncec.com

Acrobat Reader is required to view these documents. (Software available as a free download from Adobe.com)



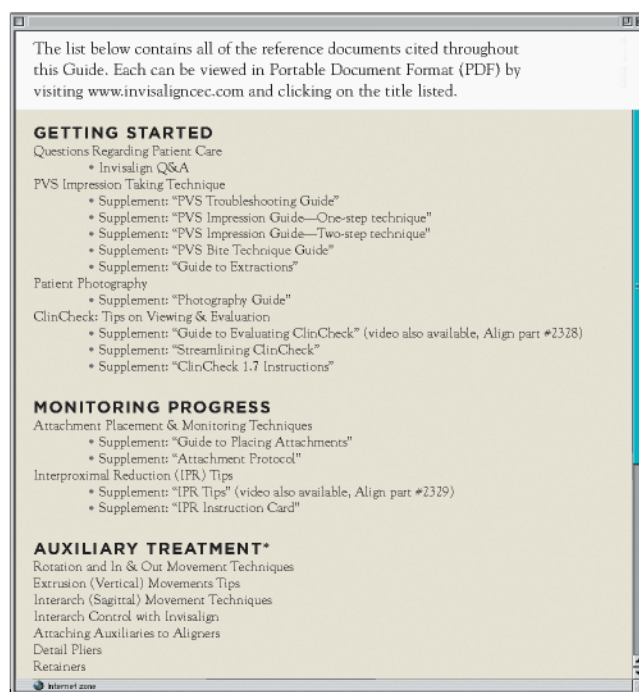

*Auxiliary treatment does not necessarily mean braces, but rather buttons, elastics or other simple and often inexpensive techniques in combination with Aligners. It can also be the use of fixed appliances on one arch or the use of traditional fixed appliances where appropriate for surgery patients.

Index

- 2nd and 3rd molars. *See* molars
- absolute extrusions, completeness of
extrusions 19
- Aligner fit and seating 1–10
Aligner popping up or anterior/
posterior rocking 3–4
correctness of fit 6
general fit issues 1–2
long Aligners 10
retention 8
short Aligners 9
tightness and retentiveness 7
undercuts 5
- Aligner lag
and residual crowding 15
residual spaces at end of treatment 16
time to express ii
- Aligner material, sensitivity to 33
- Aligner path of insertion/removal 2
- Aligners
aesthetics of 36–38
predictability of movements 25
removing with guitar pick 7
retention of 7, 8, 26
shortness of and shrinking of gingiva 9
switching 22
underlying/masked symptoms
manifesting as splint effect from 34
using current Aligner as an attachment
8, 11, 13, 31, 32
- allergy history 33
- anchorage on adjacent teeth, intrusion not
occurring 28
- anterior interference, TMD symptoms 34
- anterior openbite, tooth-specific movements
30
- anterior rocking, Aligner fit and seating 3–4
- anterior teeth
attachments 38
levelness and tooth-specific movements
18
rotations of and IPR 11
rotations of and upper lateral incisors 12
- anterior tooth interference, posterior
openbite 20
- appointments with patients ii–iv
- arch, bowing of and posterior openbite 20
- attachment pockets, using eraser pliers to
erase 31
- attachment template, ensuring seating and
bonding 1
- attachments
aesthetics of 38
Align note on 32
anterior teeth 38
assisting with rotation 13
bonding 32
coming off 8
completeness of extrusions 19
engagement of ii, 12
excessive flash 1
fit 31
intrusion not occurring 28
number of 7
reducing number of 7
rotations 12, 14
sectioning templates 7, 11, 13, 28
using current Aligner as 8, 11, 13, 31, 32
worn 28, 32
- bicuspid
rotations of 13–14
tipping or dumping 25
- black triangles, tooth-specific movements
21
- bodily movements, expansion not occurring
27
- bond surfaces, contaminated 32
- bonding
attachment template 1
attachments 32
removing of attachments 7
- bone biology
attachments 31
rotations of posterior teeth 13
time to express teeth ii
variations in and residual crowding 15
- brackets/sectional wires 13, 19, 22
- bridges, undercuts 5
- broken Aligners 35
- broken attachments 32
- bubbles in Aligners 37
- buccal-lingual attachments 13
- buccal segment, expansion via 23
- buccal segment uprighting, expansion via
and posterior openbite 20
- bur, trimming 3, 4, 5, 10
- buttons
challenging movements ii
inadequate undercuts 13
incomplete extrusions 19
transient posterior interference/intrusion
20
c-chain, virtual 16
- case refinement
orders for overcorrection 12, 16
relieving anterior interference 20
- chlorhexidine gluconate rinse, gingivitis 9
- cleaning system 36
- ClinCheck
as a charting, education tool ii
checking for black triangles 21
checking intrusive movements 28
decisions on third molars 30
default setup standards iii
number of attachments 7
objectives (box 13) iii
spaces in 17
specificity of instructions for iv
- clinical crowns. *See* crowns
- closures, space 25
- compliance, patient ii, 1
- contact binding, and residual crowding 15
- contact points, occlusal 21
- contacts
rotations of anterior teeth 11, 12
rotations of posterior teeth 13, 14
- contaminated bond surfaces 32
- coverage area of isolated teeth,
completeness of extrusions 19
- crowding
residual 15
tightness and removing Aligners 7
- crowns
Aligner fit 6
bonding attachments to 32
retention of Aligners 8
without undercuts 3
- debonding. *See* bonding
- deepbite, residual spaces at end of treatment
17
- default ClinCheck setup standards iii
- dental anatomy, changes in 4, 6
- dental pliers
distalizing/mesializing not occurring 26
incomplete extrusions 19
overcorrection 12
residual crowding 15
residual spaces at end of treatment 16
retention 8
- derailing
importance of iv
planning for iii
- diamond strips, IPR 11
- dimples, applying adjacent to an attachment
19
- discoloration of Aligners 36
- distal space, pontic material 29
- distal uprighting, anterior or lateral openbite
30
- distalizing, and tooth-specific movements
26
- distortions of impressions 1
- dumping, and tooth-specific movements 25
- eating or drinking with Aligners 36
- elastics
challenging movements ii
distalizing/mesializing not occurring 26
inadequate undercuts 13
incomplete extrusions 19
unintended intrusions 24
- engagement, of attachments ii
- eraser pliers 8, 31, 38

Index (cont'd)

- expansions
 - and bodily or tooth-specific movements 27
 - via buccal segment versus bodily expansion of entire segment 20
- extraction spaces
 - tilting or dumping 25
 - and tooth-specific movements 29
- extractions
 - Aligner popping up 3
 - bicuspid 25
 - healing time 2
 - lower incisors 23
 - root position 25
- extrusion placement, attachments 19
- extrusions
 - anterior teeth 18
 - existence of 2
 - interproximal space during 24
 - and tooth-specific movements 19
- fillings, Aligner fit 6
- fit of Aligners. *See* Aligner fit and seating
- fixed appliances ii
- flared teeth
 - undercuts 5
 - versus upright teeth 28
- flash, and Aligner fit 1
- force, sufficiency of ii
- gable bend, virtual 25
- gingiva
 - assessing 3
 - attachments 31
 - height in relation to posterior region 4
 - improvements and potential impact 9
 - simulating in ClinCheck 21
- gingiva line, suboptimal impressions leading to long Aligners 10
- glossary 40–41
- gloves, and latex allergy 33
- guitar picks, removing Aligners 7
- Hawley retainers 16, 20
- healing time, extractions 2
- history
 - of allergies 33
 - of TMJ 34
- holes in Aligners 37
- impingement, tissue 3
- impressions
 - distortions of 1
 - long Aligners 10
 - short Aligners 9
 - terminal molars 30
- imprints, overcorrection 15
- incisal papilla, inflamed 3
- incisors, lower 23
- incisors, upper lateral 12
- incomplete extrusions, tooth-specific movements 19
- incomplete tips, tooth-specific movements 22
- incomplete torque, tooth-specific movements 23
- inflamed gingiva due to 2nd molars 3
- inflamed incisal papilla 3
- initial impressions. *See* Impressions
- insertion path, Aligner 2
- insufficient leveling 20
- interarch elastics 13, 19
- interference, transient posterior 20
- interim retention, sufficiency of and teeth drifting 3
- interproximal interference, completeness
 - of extrusions 19
- interproximal reduction. *See* IPR
- interproximal space
 - during rotations and extrusions 24
 - for intrusions 28
- intra-arch elastics 19
- intrusions
 - Aligner fit and seating 4
 - not occurring 28
 - transient posterior 20
 - unintended 24
 - versus extrusions 18
- Invisalign
 - about i
 - Aligner aesthetics 36–38
 - attachment fit and bonding 31–32
 - considerations for using ii–iv
 - fit and seating 1–10
 - lost or broken Aligners 35
 - patient concerns 33–34
 - retainers 39
 - tooth-specific movements 11–30
- IPR (interproximal reduction)
 - Aligner fit and seating 2, 6
 - reproximation form 3
 - residual crowding 15
 - residual spaces at end of treatment 16
 - rotations of anterior teeth 11
 - rotations of posterior teeth 13
 - unintended intrusions 24
- jaw-related symptoms 34
- lateral incisors, upper 12
- lateral openbite, tooth-specific movements 30
- laterals, anterior teeth not rotating 12
- latex, allergy to 33
- leveling, sufficiency of and posterior openbite 20
- long Aligners, Aligner fit and seating 10
- lost Aligners 35
- lower incisors, extractions 23
- marking attachments, patients 31
- mesial space, pontic material 29
- mesializing, and tooth-specific movements 26
- mid-course corrections iii, 3
- molar region, posterior openbite 20
- molars
 - anterior or lateral openbite 30
 - including third molars in treatment decision 1
 - inflamed gingiva 3
 - supereruptions 30, 34
- monitoring
 - contacts 11, 13, 19, 28
 - importance of iv
 - treatment ii–iii
 - See also* ClinCheck
 - morphology, tooth 13
 - mouth rinse with warm water, removing Aligners 7
 - movements
 - absence of causing short Aligners 9
 - predictability of ii, 25
 - See also* tooth-specific movements
 - non-compliance, patient 1
 - non-occlusal coverage of terminal molar, anterior or lateral openbite 30
 - occlusal contact points 21
 - occlusal interference, attachment bonding 32
 - openbite, tooth-specific movements 20, 30
 - overcorrection, for case refinement orders 12
 - overjet
 - and residual crowding 15
 - rotations of anterior teeth 11
 - pain, jaw 34
 - papilla
 - black triangles 21
 - inflamed incisal 3
 - patient concerns
 - sensitivity to Aligner material 33
 - TMD symptoms 33
- patients
 - appointments with ii–iv
 - compliance ii, 1
 - keeping previous Aligners 35
 - marking attachments 31
 - periodically compromised teeth, undercuts 5
 - placement of attachments 32
 - planning, for detailing iii
 - plastics, allergy to 33
 - polishing wheel 10

Index (cont'd)

pontic material
 extraction site space not closing 29
 mesial/distal space 29
 pontics, undercuts 5
 porcelain, bonding attachments to 32
 position of teeth, Aligner path of
 insertion/removal 2
 posterior openbite, tooth-specific
 movements 20
 posterior region, gingiva height in
 relation to 4
 posterior rocking, Aligner fit and
 seating 3–4
 posterior teeth, rotations of 13–14
 Pre-PVS extraction, Aligner fit 6
 Pre-PVS IPR cases 3
 predictability
 of distalizing and mesializing 26
 of movements ii, 25
 programming and 19
 of torque 23
 premolar region, posterior openbite 20
 premolars, rotations of 13–14
 programming predictable movements 19
 PVS impression
 quality of 3
 terminal molars 30
 recession, undercuts 5
 records, importance of quality iii, 1
 reducing number of attachments 7
 removal path, Aligner 2
 removing Aligners 7
 residual crowding, and tooth-specific
 movements 15
 residual spaces, and tooth-specific
 movements 16–17
 restorations, and Aligner fit 4, 6
 retainers
 frequently asked questions 39
 Hawley retainers 16, 20
 vacuum retainers 3, 6, 34

retention
 Aligner fit and seating 8
 during extraction/Pre-PVS IPR 3
 rocking, anterior/posterior 3–4
 root position, extraction cases 25
 rotations
 of anterior teeth 11–12
 interproximal space during 24
 of posterior teeth 13–14
 seating of Aligner. *See* Aligner fit
 and seating
 second molars. *See* molars
 sectioning templates 7, 11, 13, 28
 sensitivity to Aligner material 33
 short Aligners, Aligner fit and seating 9
 skeletal components
 expansion not occurring 27
 incomplete torque 23
 sleeping, jaw clenching 34
 smoking with Aligners 36
 space
 adequacy of IPR 2
 IPR and rotations of anterior teeth 11
 residual 16–17
 for teeth ii
 span of space closures, and tipping or
 dumping 25
 splint effect, from Aligners 34
 staining of Aligners 36
 subgingival IPR ledge, residual spaces at
 end of treatment 17
 supereruptions, molars 30, 34
 surgery, with skeletal component to
 expansion 27
 switching, Aligners 22
 teenagers
 inflamed gingiva due to 2nd molars 3
 retention and clinical crown length 8
 teeth
 shape of and black triangles 21
 tracking of ii
 See also movements; tooth-specific
 movements

teeth drifting
 correctness of Aligner fit 6
 sufficiency of interim retention 3
 templates, sectioning 7, 11, 13, 28
 terminal molars. *See* molars
 third molars. *See* molars
 time
 to express teeth ii
 healing extractions 2
 See also wear time
 tipped molar, anterior or lateral openbite 30
 tipped teeth, undercuts 5
 tipping, and tooth-specific movements 25
 tips, and tooth-specific movements 22
 tissue impingement 3
 TMD symptoms, patient concerns 34
 tooth crowns lengths, anterior teeth 18
 tooth morphology
 and residual crowding 15
 rotations of posterior teeth 13
 tooth size discrepancy, overjet 16
 tooth-specific movements 11–30
 anterior or lateral openbite 30
 anterior teeth not level 18
 black triangles 21
 distalizing/mesializing not occurring 26
 expansion not occurring 27
 extraction site space not closing 29
 incomplete extrusions 19
 incomplete tips 22
 incomplete torque 23
 intrusion not occurring 28
 posterior openbite 20
 residual crowding 15
 residual spaces at end of treatment
 16–17
 rotations of anterior teeth 11–12
 rotations of posterior teeth 13–14
 unintended intrusions 24
 unwanted tipping/dumping 25
 torque, and tooth-specific movements 23
 tracking, actual versus modeled progress ii

transient posterior interference (intrusion,
 posterior open bite 20
 triangles, black 21
 trimming Aligners
 fit and seating 9
 preventing supereruptions 30
 trimming bur 3, 4, 5, 10
 undercur area
 incomplete tips 22
 incomplete torque 23
 undercuts
 adequacy of and rotations of posterior
 teeth 13
 Aligner fit and seating 5
 crowns without 3
 extrusions 19
 severity and Aligner fit 2
 tightness and removing Aligners 7
 underlying symptoms manifesting as splint
 effect from Aligners 34
 unintended intrusions
 existence of 2
 tooth-specific movements 24
 upper lateral incisors, rotations of anterior
 teeth 12
 upright teeth versus flared teeth 28
 vacuum retainers 3, 6, 34
 veneers, bonding attachments to 32
 virtual c-chain 16
 virtual gable bend, tipping/dumping 25
 wear time
 incomplete torque 23
 and rotations of anterior teeth 11
 wires
 likened to engaged attachments ii
 See also brackets/sectional wires
 worn attachments 28, 32

Credits

Align Technology, Inc. would like to thank the following clinicians who contributed to and reviewed this Guide.

Dr. Zahra Ammari

Dr. Doug Brandt

Dr. Robert Brewka

Dr. David Chenin

Dr. Craig Crawford

Dr. Mitra Derakhshan

Dr. Ken Fischer

Dr. Eric Kuo

Dr. Mark Perelmutter

Dr. Thom Rosenbarger

Dr. Lou Shuman

Dr. Michael Steinberg

Dr. Rene Sterental

Dr. Rob van den Berg

Dr. Damon Wilkerson

Dr. Randol Womack

We hope you find this Guide useful. Please do not hesitate to contact us with additional Tips & Techniques (tips may be submitted through the Online Clinical Education Center at www.invisaligncec.com) that will continue to expand the body of clinical knowledge around Invisalign.