FRANK H. NETTER, MD

Atlas of **Human Anatomy**

4th Edition



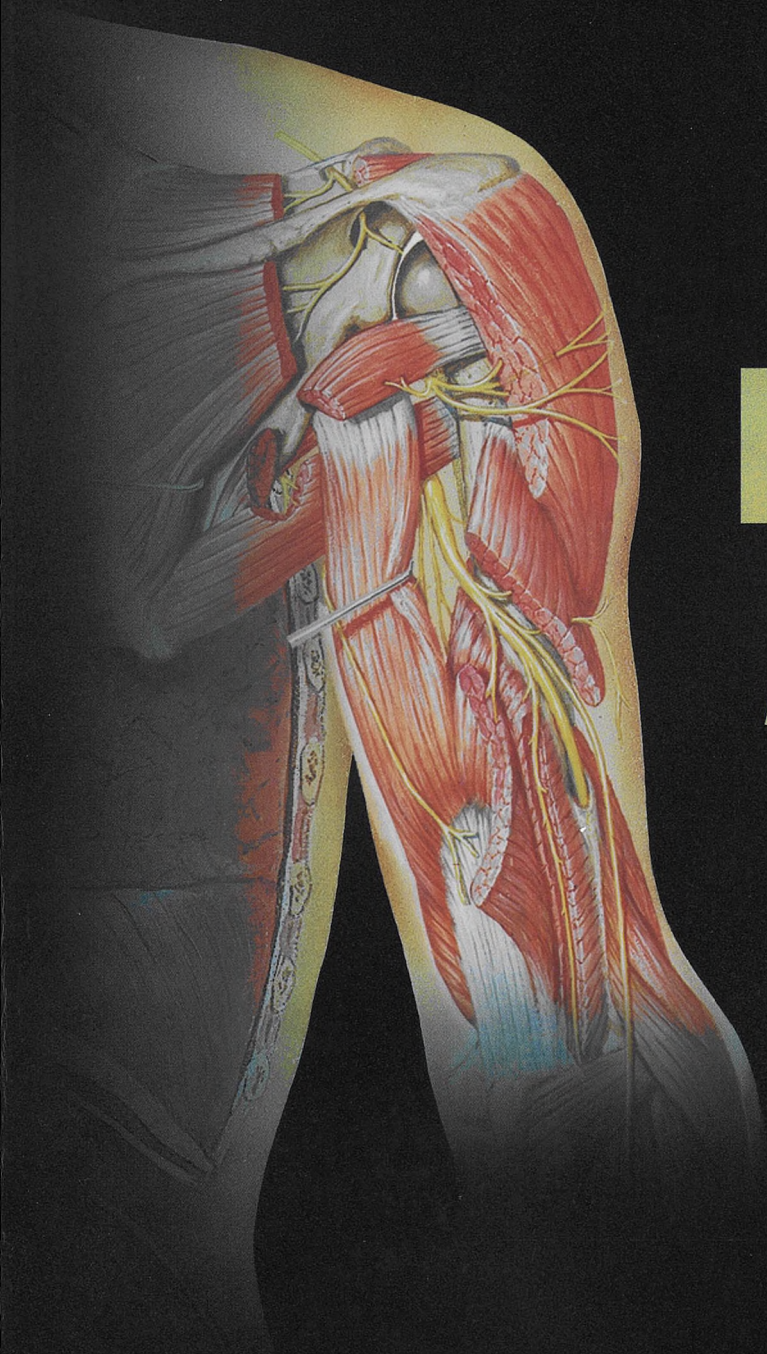

*F. Netter
M.D.*

BTL EX1015

IPR2024-00703

U.S. Patent No. 8,961,511

www.netteranatomy.com

unlocks access to over 50 plates from
Atlas of **Human Anatomy, 4th Edition**, and much more!

Thank you for purchasing
Atlas of Human Anatomy, 4th Edition.
Your purchase entitles you to free online access to
www.netteranatomy.com where you'll find...

- Over 50 of the most important anatomy illustrations from the book.
- Interactive Anatomy Dissection Modules provided by the University of North Carolina.
- Radiographs, CT scans, MRIs, and angiograms with "labels on/off" buttons for self testing.
- QuickTime movies of stacked, transverse, and sectional images from the Visible Human Project (VHP).
- Integration links to other STUDENT CONSULT titles.
- Netter Special Areas such as:
 - Anatomy Lab
 - Review Center
 - Clinical Anatomy
 - Surgical Anatomy
- And more!

Add this title to your STUDENT CONSULT library and search across all your favorite textbooks.

How to register

Scratch off the sticker on the right to get your **unique** PIN number.

Connect to the internet and go to
www.netteranatomy.com
for simple instructions on how to register – you'll need your PIN number for registration.

Access to and use of the online editions of textbooks through the STUDENT CONSULT website is for individuals only; library and institutional access and use are strictly prohibited. For information on products and services available for institutional access, please contact our Account Support Center at (+1) 877-857-1047.

Important note: Purchase of this book includes access to the online version of this edition for use exclusively by the individual purchaser from the launch of the site. This licence and access to the online version operates strictly on the basis of a single user per PIN number. **The sharing of passwords is strictly prohibited, and any attempt to do so will invalidate the password.** Access may not be shared, resold or otherwise circulated and will terminate on publication of the next edition of this book. Full details and terms of use are available upon registration and access will be subject to your acceptance of these terms of use.

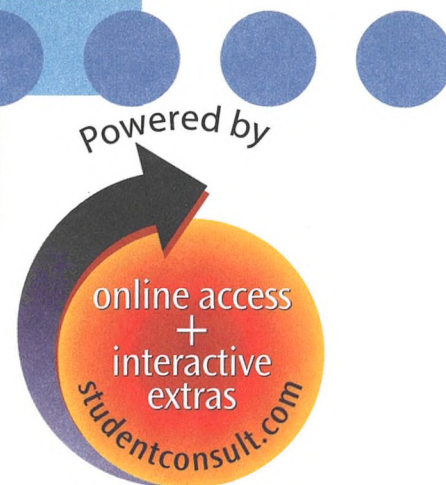

Note

**Book cannot be returned
once panel is scratched off**

**Scratch off the sticker
with care!**

**Scratch off
Below**



Atlas of
Human Anatomy

F. Netter M.D.

Consulting Editors

Jennifer K. Brueckner, PhD

Assistant Professor
Department of Anatomy and Neurobiology
University of Kentucky College of Medicine
Lexington, Kentucky

Stephen W. Carmichael, PhD, DSc

Professor
Departments of Anatomy and Orthopedic Surgery
Mayo Clinic
Rochester, Minnesota

Thomas R. Gest, PhD

Associate Professor
Division of Anatomical Sciences and Department
of Medical Education
University of Michigan Medical School
Ann Arbor, Michigan

Noelle A. Granger, PhD

Professor
Department of Cell and Developmental Biology
University of North Carolina School of Medicine
Chapel Hill, North Carolina

John T. Hansen, PhD

Professor of Neurobiology and Anatomy
Associate Dean for Admissions
University of Rochester School of Medicine and Dentistry
Rochester, New York

Anil H. Walji, MD, PhD

Professor and Director, Division of Anatomy
Professor of Radiology and Diagnostic Imaging
Professor of Surgery
Faculty of Medicine and Dentistry
University of Alberta
Edmonton, Alberta, Canada

Atlas of **Human Anatomy**

Fourth Edition

Frank H. Netter, MD



1600 John F. Kennedy Boulevard
Suite 1800
Philadelphia, Pennsylvania 19103-2899

Atlas of Human Anatomy Fourth Edition	Edition with Student Consult Access:	ISBN-13: 978-1-4160-3385-1 ISBN-10: 1-4160-3385-8
	Professional Edition:	ISBN-13: 978-1-4160-3699-9 ISBN-10: 1-4160-3699-7
	International Edition:	ISBN-13: 978-0-8089-2384-8 ISBN-10: 0-8089-2384-6
	Enhanced International Edition with Student Consult Access:	ISBN-13: 978-0-8089-2379-4 ISBN-10: 0-8089-2379-X

Copyright © 2006, 2003, 1997, 1989 by Saunders, an imprint of Elsevier Inc.

All rights reserved. No part of this book may be produced or transmitted in any form or by any means, electronic or mechanical, including photocopying, recording, or any information storage and retrieval system, without permission in writing from the publishers. Permissions for Netter Art figures may be sought directly from Elsevier's Health Science Licensing Department in Philadelphia, Pennsylvania, USA: phone 1-800-523-1649, ext. 3276, or 215-239-3276; email: H.Licensing@elsevier.com.

NOTICE

Neither the Publisher nor the Editors assume any responsibility for any loss or injury and/or damage to persons or property arising out of or related to any use of the material contained in this book. It is the responsibility of the treating practitioner, relying on independent expertise and knowledge of the patient, to determine the best treatment and method of application for the patient.

Previous editions copyrighted 2003, 1997, 1989.

Acquisitions Editor: Anne Lenehan
Developmental Editor: Marybeth Thiel
Publishing Services Manager: Frank Polizzano
Senior Project Manager: Cecelia Bayruns
Design Direction: Louis Forgione
Illustration Manager: Cecilia Nuyianes
Cover Design Concept: Madelene Hyde
Marketing Manager: Megan Poles

Printed in the United States of America.

Last digit is the print number: 9 8 7 6 5 4 3 2 1

Working together to grow
libraries in developing countries

www.elsevier.com | www.bookaid.org | www.sabre.org

ELSEVIER

BOOK AID
International

Sabre Foundation

Section 1 Head and Neck

Topographic Anatomy	Plate	1
Bones and Ligaments	Plates	2–22
Superficial Face	Plates	23–26
Neck	Plates	27–35
Nasal Region	Plates	36–50
Oral Region	Plates	51–62
Pharynx	Plates	63–73
Thyroid Gland and Larynx	Plates	74–80
Orbit and Contents	Plates	81–91
Ear	Plates	92–98
Meninges and Brain	Plates	99–115
Cranial and Cervical Nerves	Plates	116–135
Cerebral Vasculature	Plates	136–148
Regional Scans	Plates	149–151

Section 2 Back and Spinal Cord

Topographic Anatomy	Plate	152
Bones and Ligaments	Plates	153–159
Spinal Cord	Plates	160–173
Muscles and Nerves	Plates	174–180

Section 3 Thorax

Topographic Anatomy	Plate	181
Mammary Gland	Plates	182–184
Body Wall	Plates	185–195
Lungs	Plates	196–210
Heart	Plates	211–229
Mediastinum	Plates	230–241
Regional Scans	Plate	242
Cross-Sectional Anatomy	Plates	243–246

Section 4 Abdomen

Topographic Anatomy	Plate	247
Body Wall	Plates	248–267
Peritoneal Cavity	Plates	268–274
Viscera (Gut)	Plates	275–285
Viscera (Accessory Organs)	Plates	286–299
Visceral Vasculature	Plates	300–317
Innervation	Plates	318–328
Kidneys and Suprarenal Glands	Plates	329–347
Abdominal Sections	Plates	348–349
Regional Scans	Plate	350

Section 5

Pelvis and Perineum

Topographic Anatomy	Plate	351
Bones and Ligaments	Plates	352–355
Pelvic Floor and Contents	Plates	356–364
Urinary Bladder	Plates	365–368
Uterus, Vagina, and Supporting Structures	Plates	369–375
Regional Transverse Section	Plate	376
Perineum and External Genitalia: Female	Plates	377–379
Perineum and External Genitalia: Male	Plates	380–387
Homologues of Genitalia	Plates	388–389
Testis, Epididymis, and Ductus Deferens	Plate	390
Rectum	Plates	391–396
Regional Scans	Plate	397
Vasculature	Plates	398–408
Innervation	Plates	409–417

Section 6

Upper Limb

Topographic Anatomy	Plate	418
Shoulder and Axilla	Plates	419–430
Arm	Plates	431–435
Elbow and Forearm	Plates	436–451
Wrist and Hand	Plates	452–471
Neurovasculature	Plates	472–483
Regional Scans	Plate	484

Section 7

Lower Limb

Topographic Anatomy	Plate	485
Hip and Thigh	Plates	486–505
Knee	Plates	506–512
Leg	Plates	513–522
Ankle and Foot	Plates	523–537
Neurovasculature	Plates	538–546
Regional Scans	Plate	547

Section 8

Cross-Sectional Anatomy

Key Figure for Cross Sections	Plate	548
References		
Index		

Section 5 Pelvis and Perineum



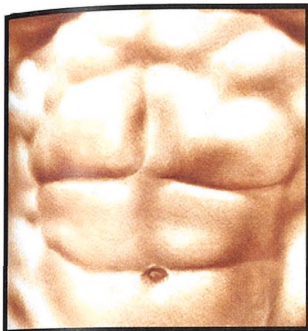

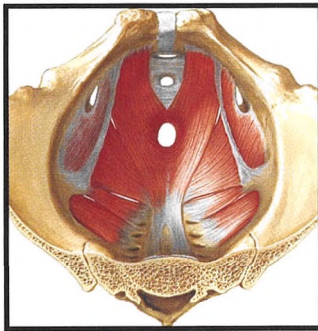

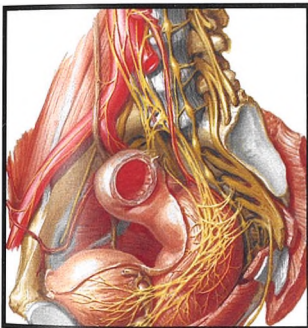

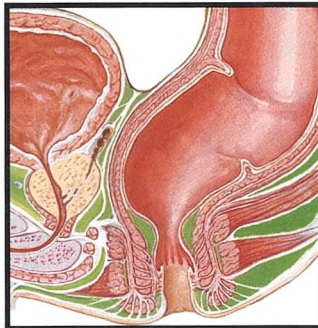

Topographic Anatomy

Plate 351

351 Pelvis and Perineum

Bones and Ligaments

Plates 352–355

352 Bones and Ligaments of Pelvis

353 Bones and Ligaments of Pelvis (continued)

354 Sex Differences of Pelvis: Measurements

355 Radiographs of the Male and Female Pelvis

Pelvic Floor and Contents

Plates 356–364

356 Pelvic Diaphragm: Female

357 Pelvic Diaphragm: Female (continued)

358 Pelvic Diaphragm: Male

359 Pelvic Diaphragm: Male (continued)

360 Pelvic Viscera and Perineum: Female

361 Pelvic Viscera and Perineum: Male

362 Pelvic Contents: Female

363 Pelvic Contents: Male

364 Endopelvic Fascia and Potential Spaces

Urinary Bladder

Plates 365–368

365 Urinary Bladder: Orientation and Supports

366 Urinary Bladder: Female and Male

367 Sphincters

368 Male and Female Cystourethrograms

Pelvis and Perineum

Uterus, Vagina, and Supporting Structures

Plates 369–375

- 369** Pelvic Viscera: Female
- 370** Uterus, Vagina, and Supporting Structures
- 371** Uterus and Adnexa
- 372** Pelvic Ligaments
- 373** Uterus: Age Changes and Muscle Pattern
- 374** Uterus: Position and Prolapse
- 375** Ectopic Pregnancy

Regional Transverse Section

Plate 376

- 376** Male Pelvis: Bladder–Prostate Junction

Perineum and External Genitalia: Female

Plates 377–379

- 377** Female Perineum and External Genitalia (Pudendum or Vulva)
- 378** Female Perineum (Superficial Dissection)
- 379** Female Perineum and Deep Perineum

Perineum and External Genitalia: Male

Plates 380–387

- 380** Perineum and External Genitalia (Superficial Dissection)
- 381** Perineum and External Genitalia (Deeper Dissection)
- 382** Penis
- 383** Perineal Spaces
- 384** Prostate and Seminal Vesicles
- 385** Urethra
- 386** Descent of Testis
- 387** Scrotum and Contents

Homologues of Genitalia

Plates 388–389

- 388** Homologues of External Genitalia
- 389** Homologues of Internal Genitalia

Testis, Epididymis, and Ductus Deferens

Plate 390

- 390** Testis, Epididymis, and Ductus Deferens

Rectum

Plates 391–396

- 391** Rectum in Situ: Female and Male
- 392** Ischioanal Fossae
- 393** Rectum and Anal Canal
- 394** Anorectal Musculature
- 395** External Anal Sphincter Muscle: Perineal Views
- 396** Actual and Potential Perineopelvic Spaces

Regional Scans

Plate 397

- 397** Pelvic Scans: Sagittal MR Images

Vasculature

Plates 398–408

- 398** Arteries of Rectum and Anal Canal (Male)
- 399** Veins of Rectum and Anal Canal (Female)
- 400** Arteries and Veins of Pelvic Organs: Female
- 401** Arteries and Veins of Testis
- 402** Arteries and Veins of Pelvis: Female
- 403** Arteries and Veins of Pelvis: Male
- 404** Arteries and Veins of Perineum and Uterus
- 405** Arteries and Veins of Perineum: Male
- 406** Lymph Vessels and Nodes of Pelvis and Genitalia: Female
- 407** Lymph Vessels and Nodes of Perineum: Female
- 408** Lymph Vessels and Nodes of Pelvis and Genitalia: Male

Innervation

Plates 409–417

- 409** Nerves of External Genitalia: Male
- 410** Nerves of Pelvic Viscera: Male
- 411** Nerves of Perineum: Male
- 412** Nerves of Pelvic Viscera: Female
- 413** Nerves of Perineum and External Genitalia: Female
- 414** Neuropathways in Parturition
- 415** Innervation of Female Reproductive Organs: Schema
- 416** Innervation of Male Reproductive Organs: Schema
- 417** Innervation of Urinary Bladder and Lower Ureter: Schema

See also Plates 263, 366, 370, 392

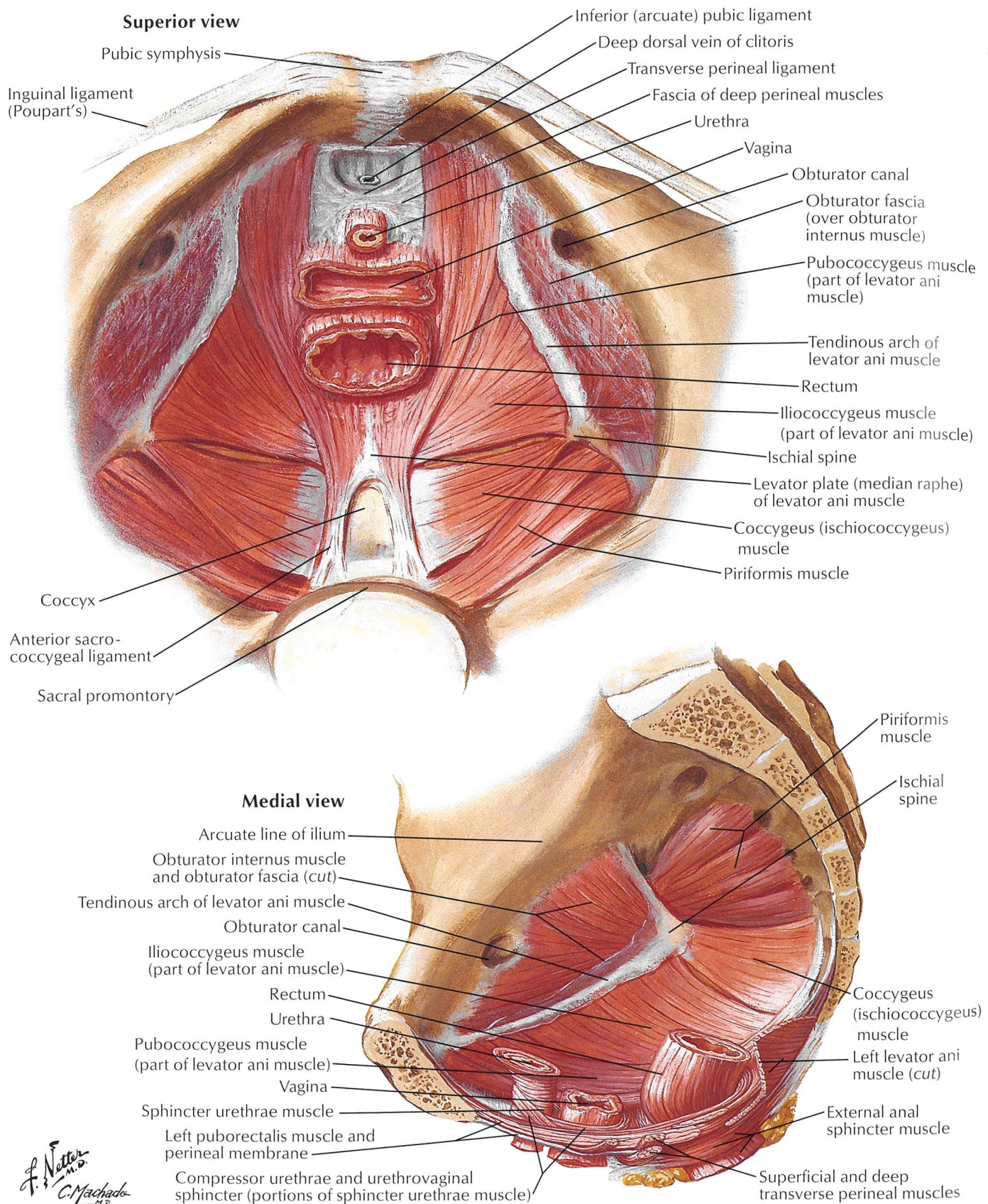

For urogenital diaphragm see **Plate 379**

Inferior view



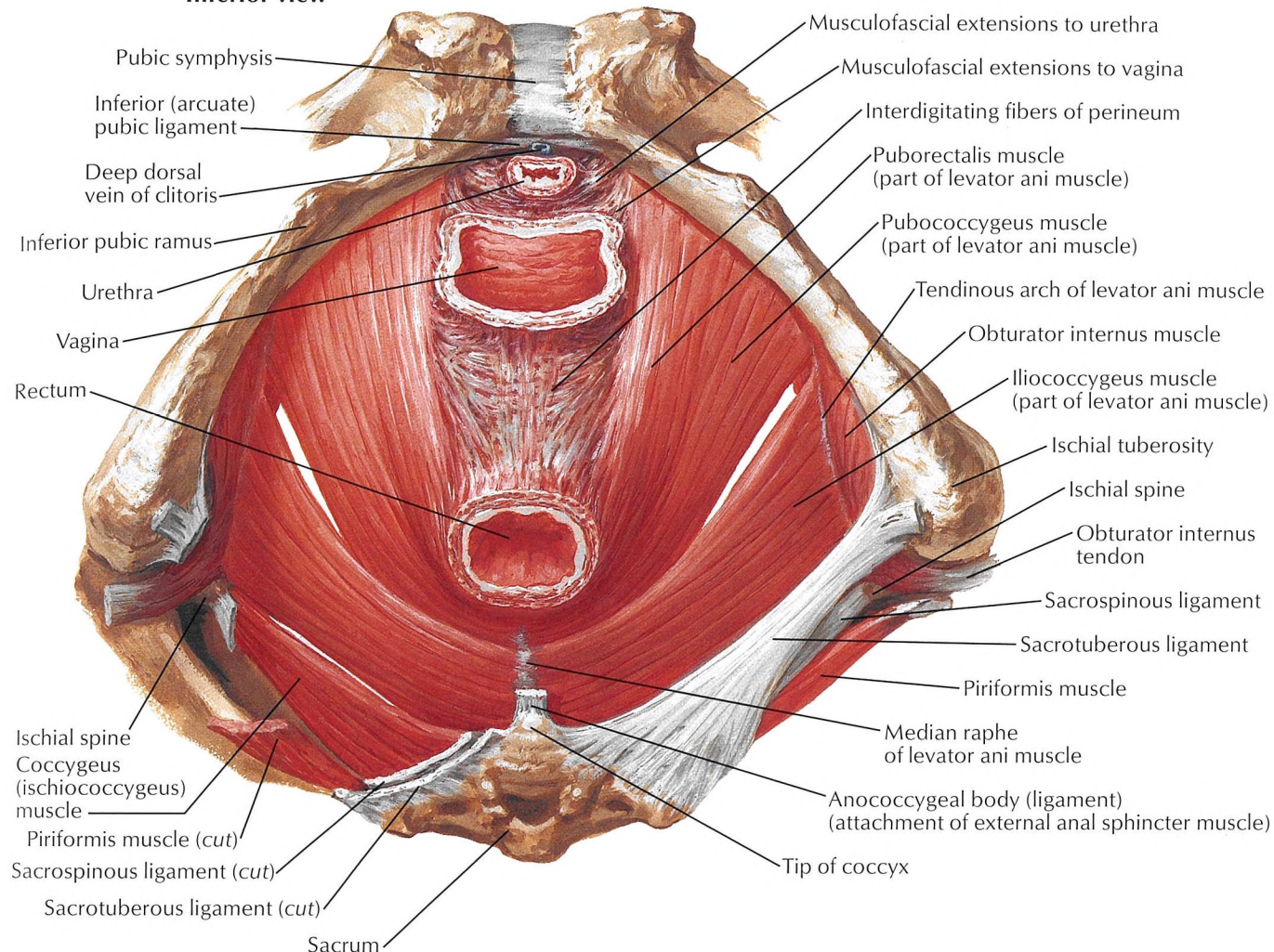

Lateral view

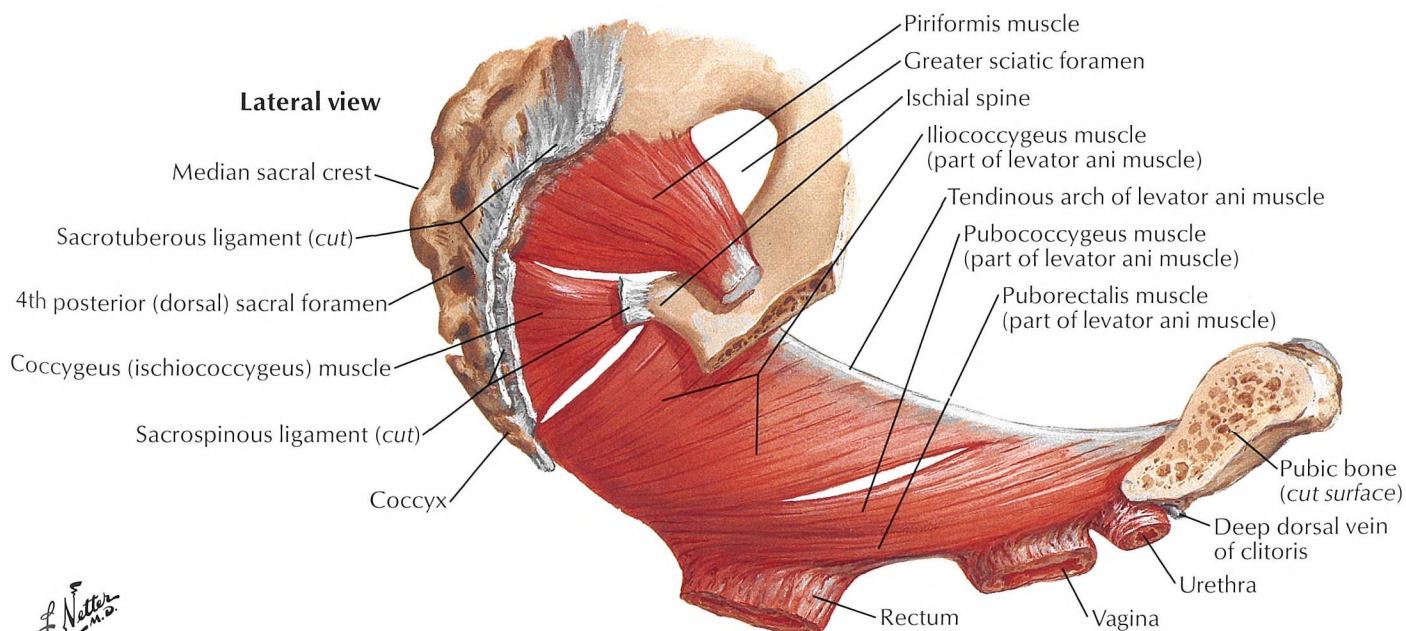

Paramedian (sagittal) dissection

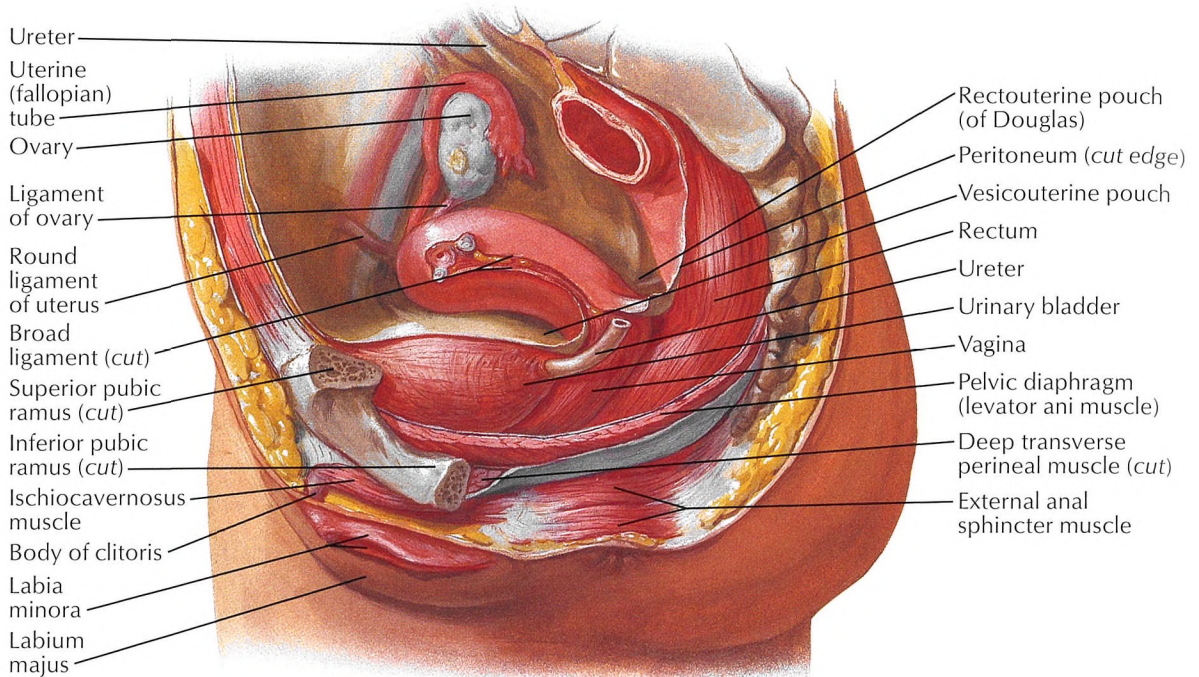

Median (sagittal) section

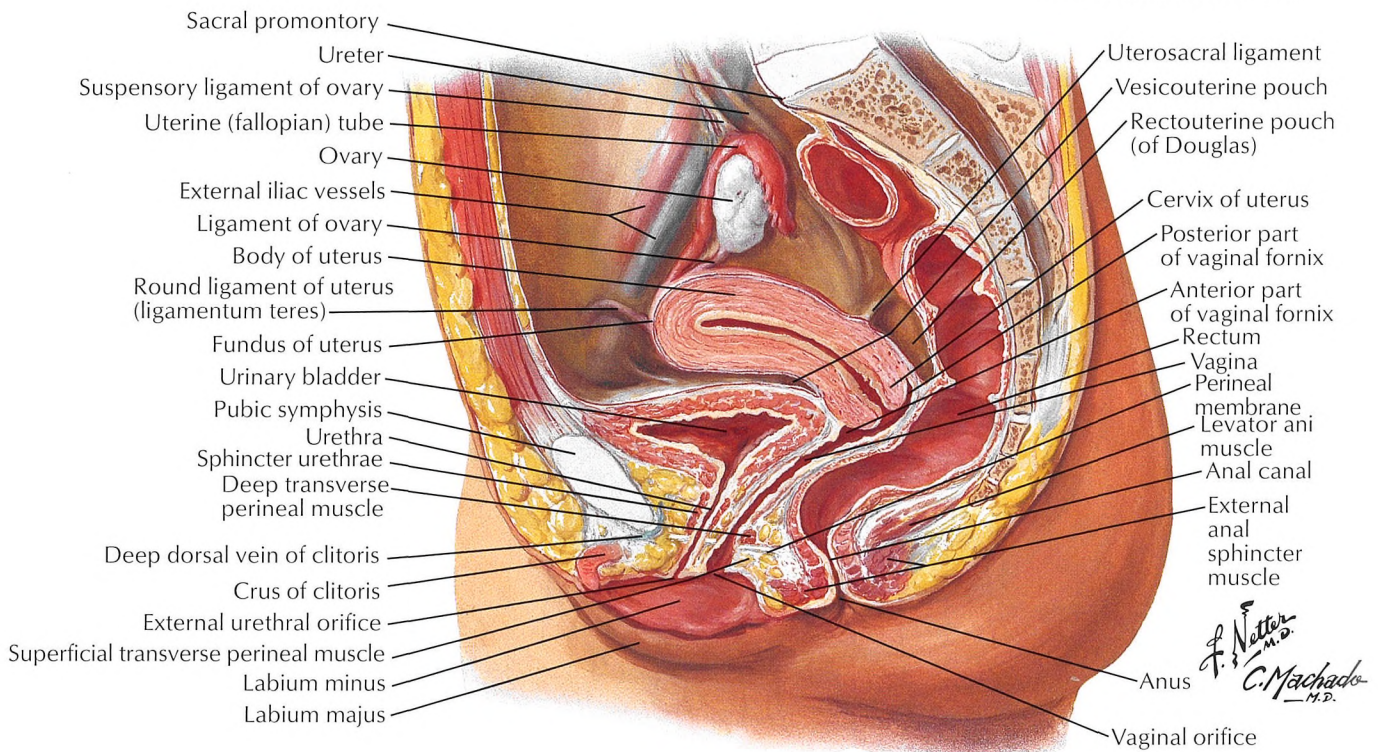

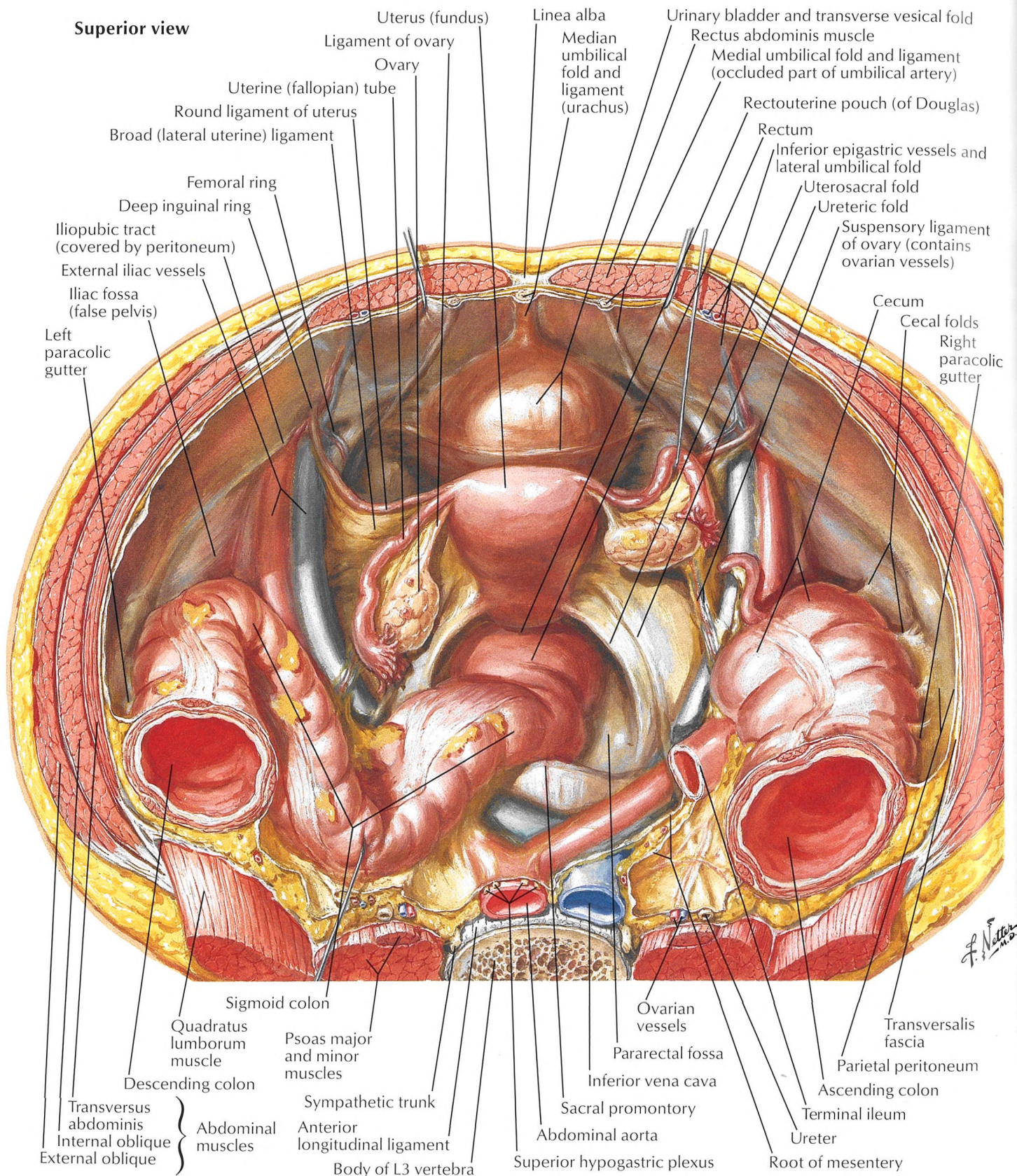

Female: superior view (peritoneum and loose areolar tissue removed)



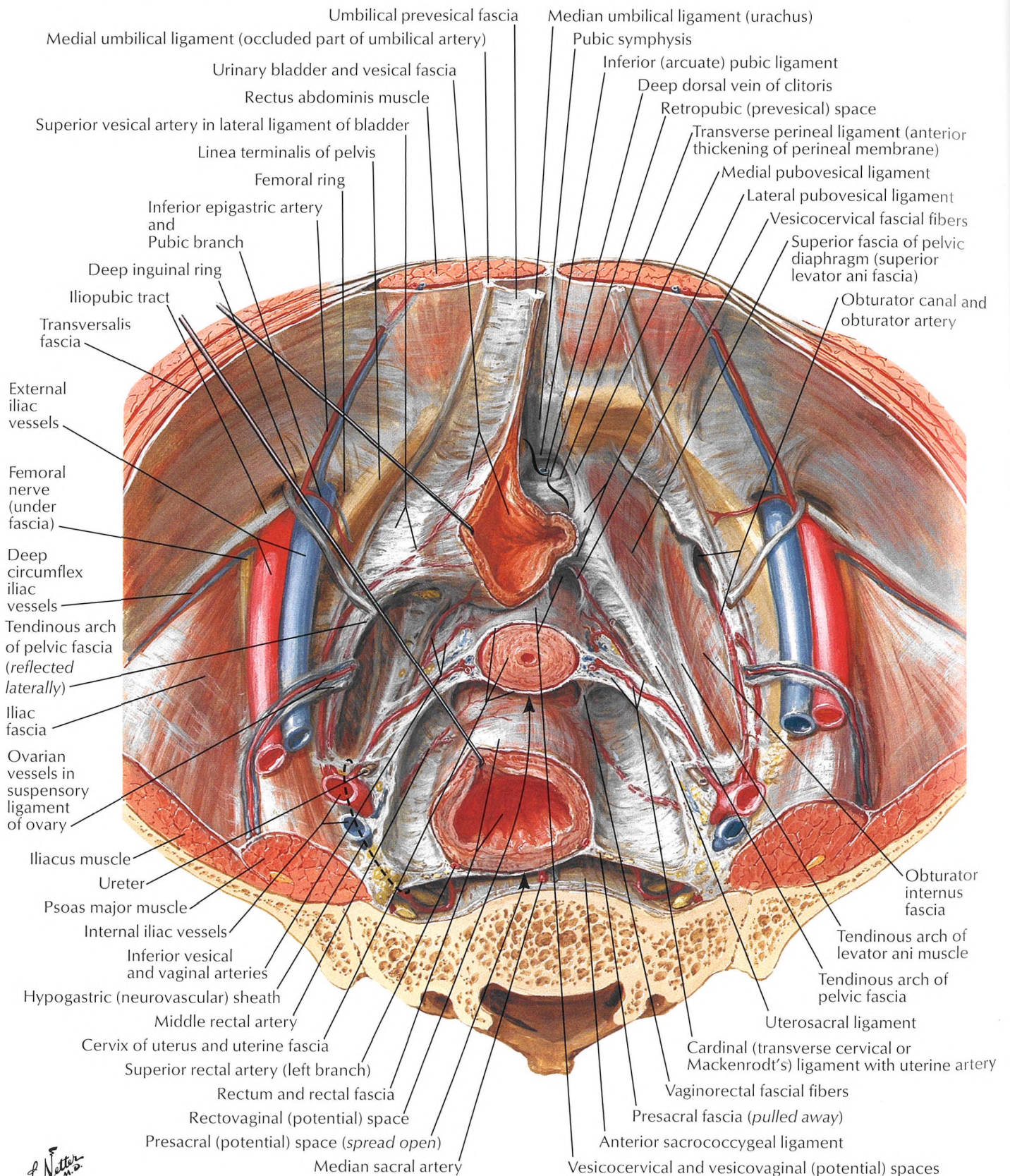

Female: midsagittal section



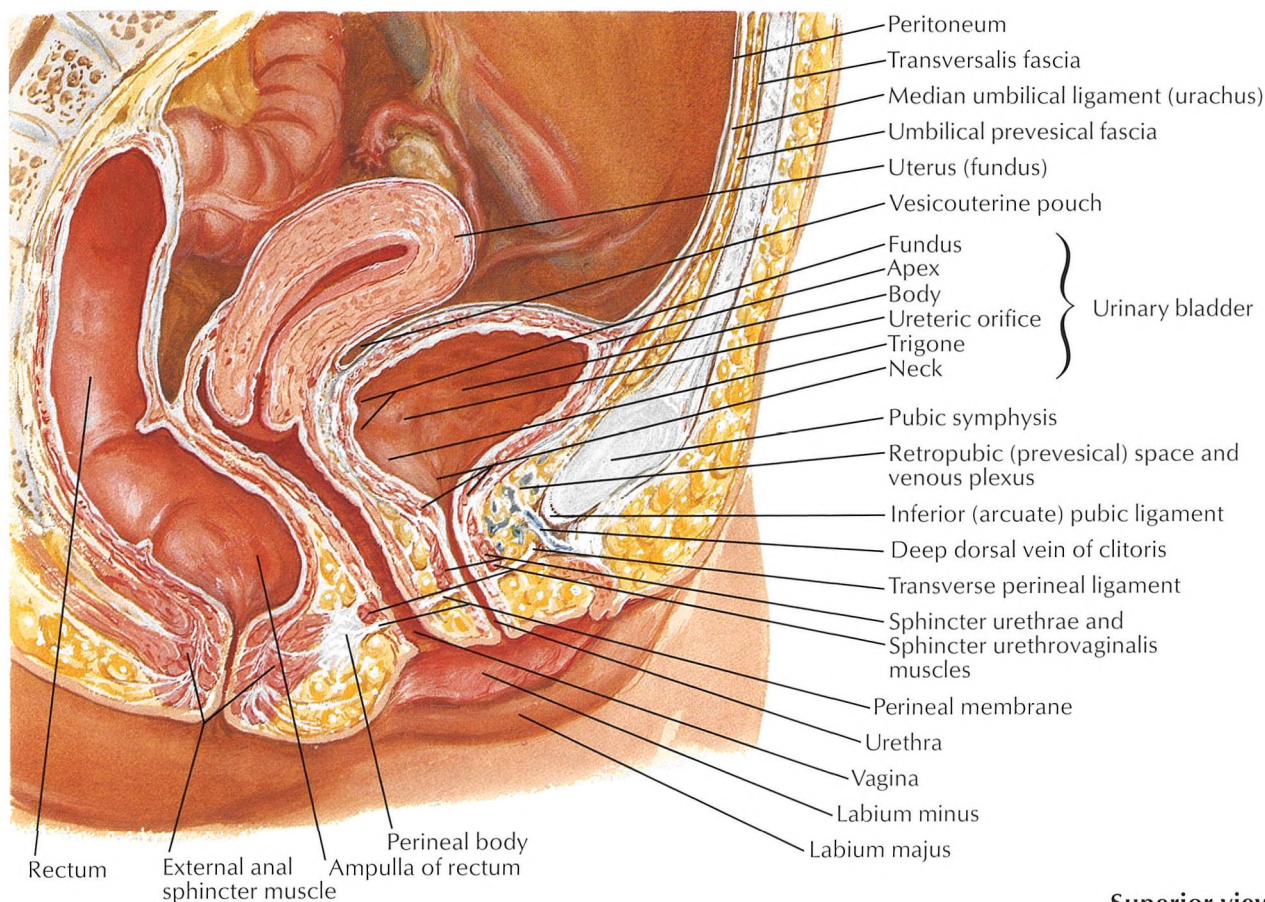

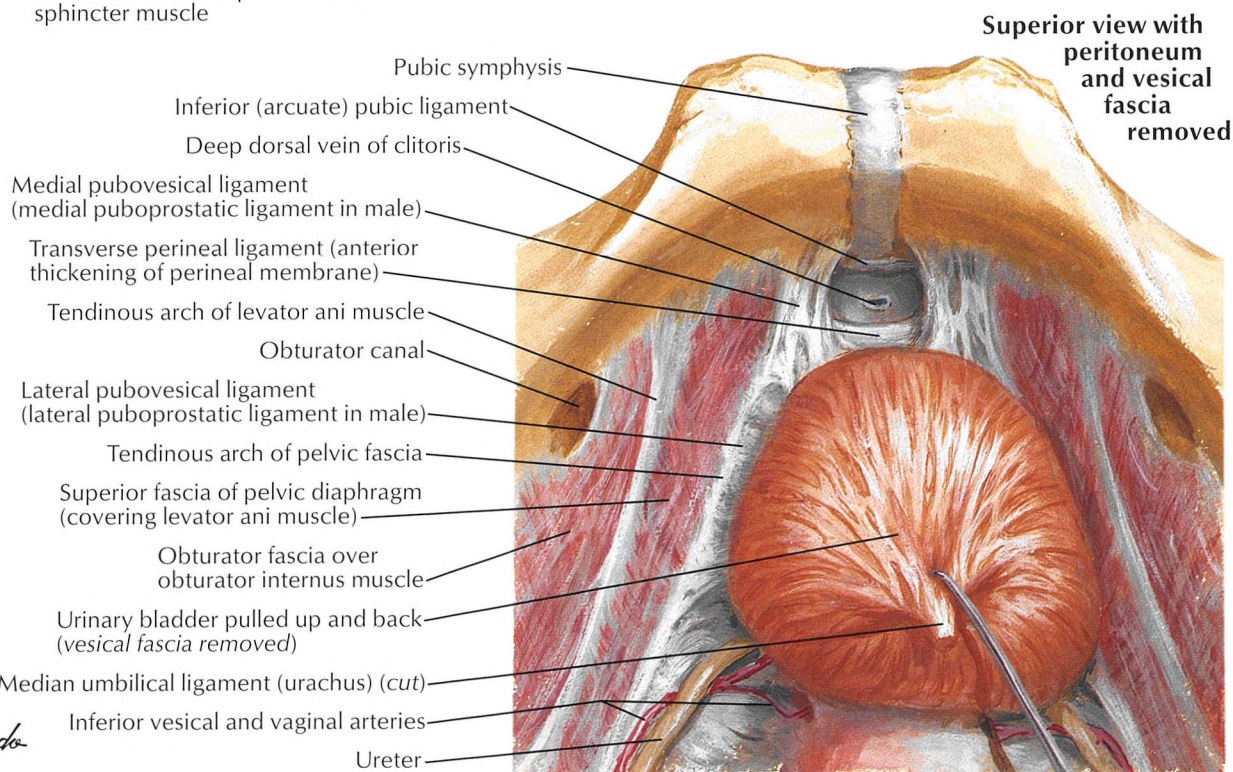

J. Natter
C. Machado
— 1930 —

Urinary Bladder: Female and Male

See also Plates 343, 360, 361, 365, 400, 402, 403, 417



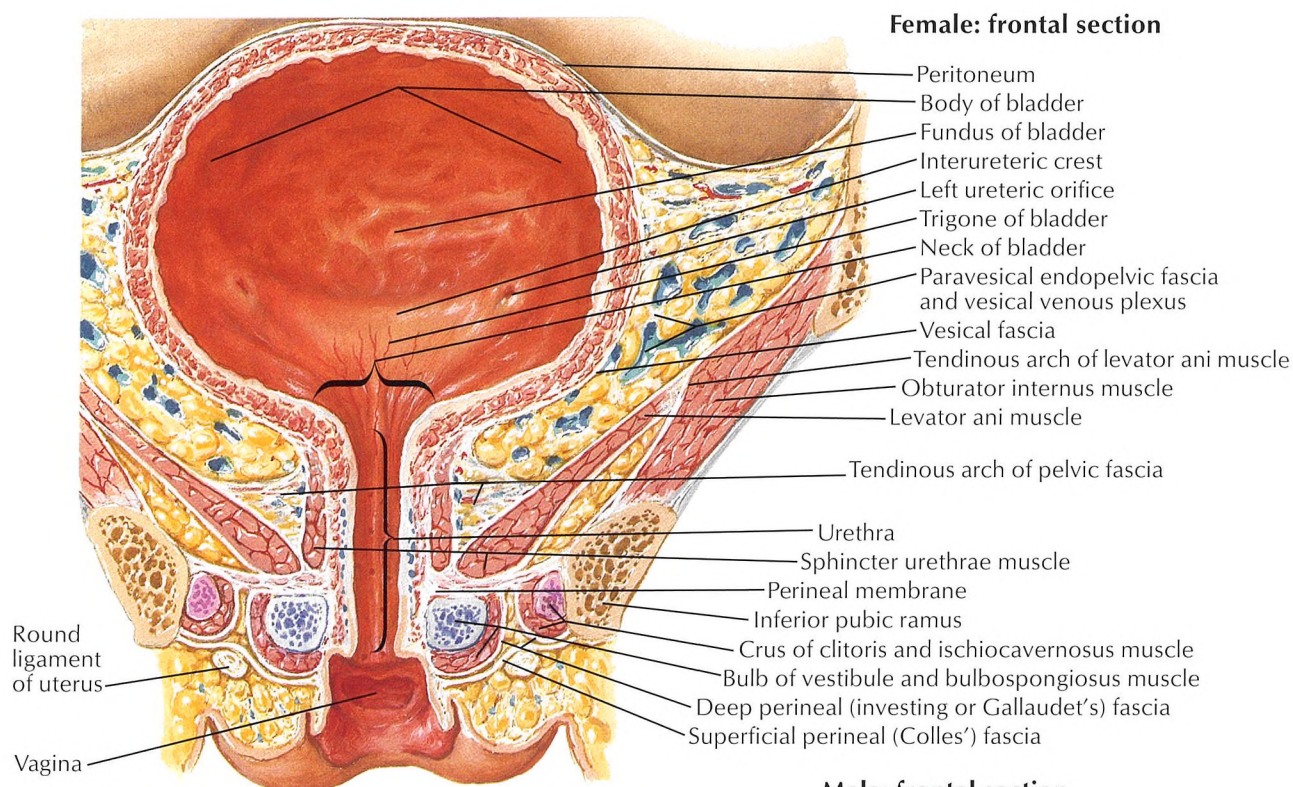

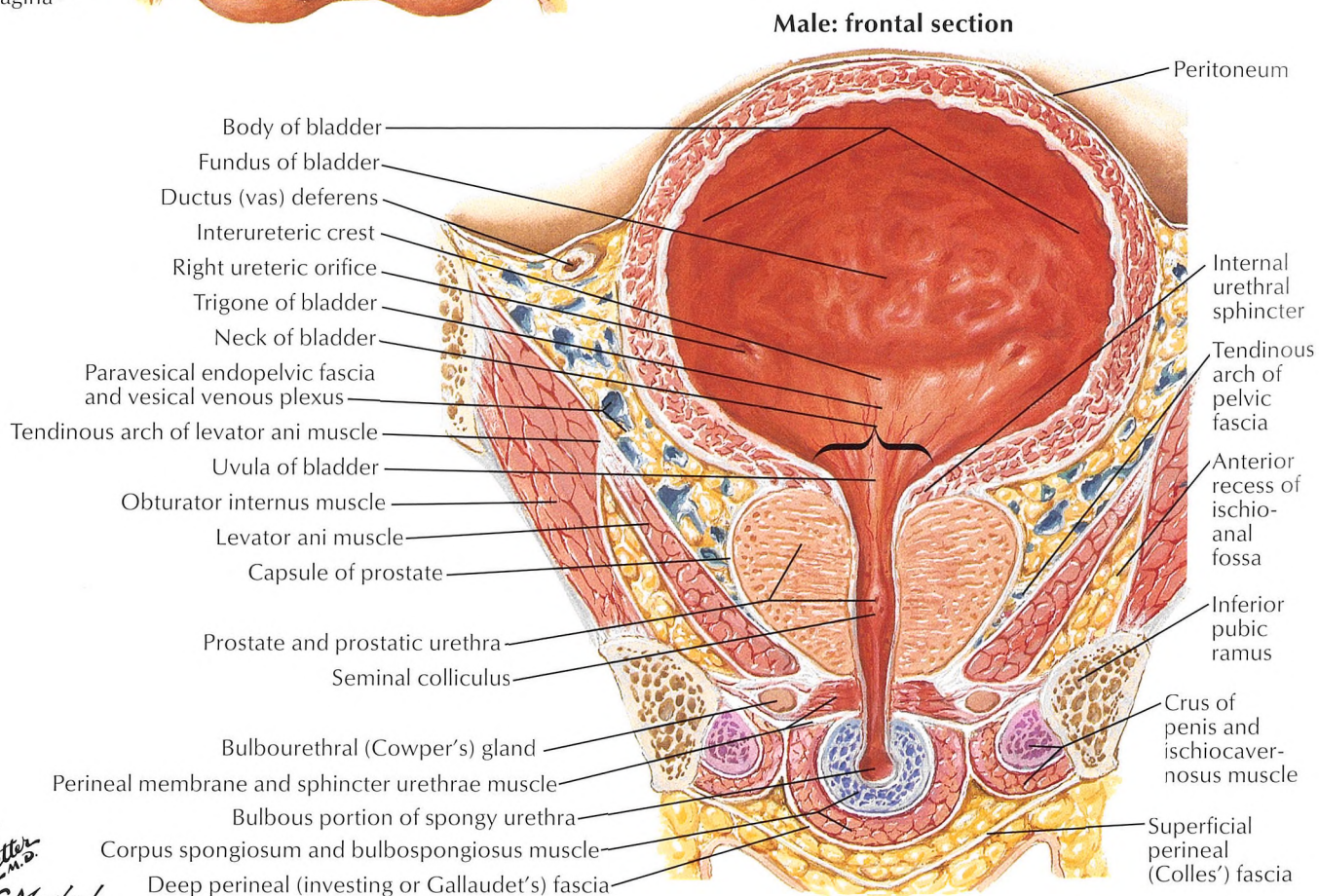

F. Netter M.D.
C. Machado M.D.

Superior view with peritoneum intact

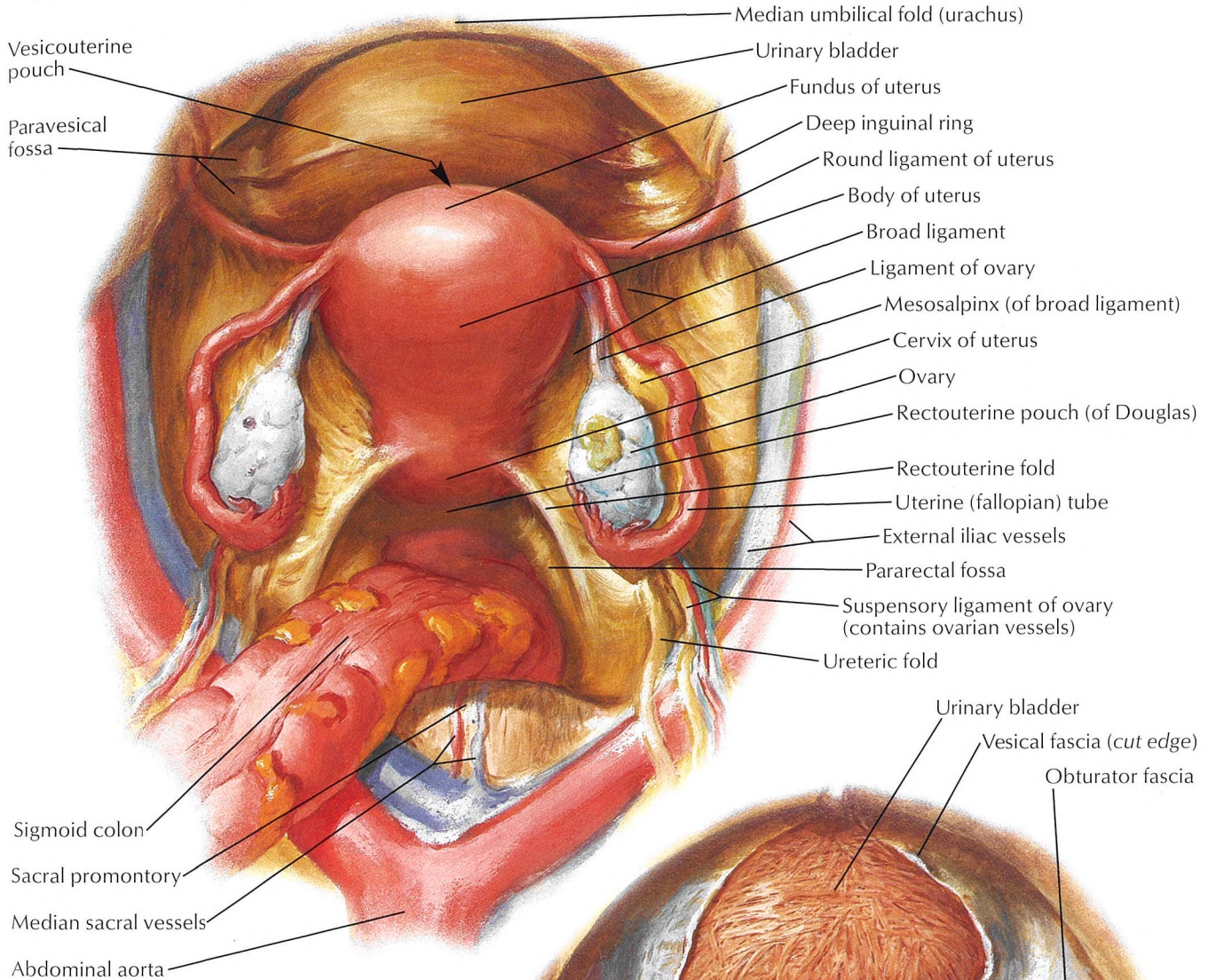

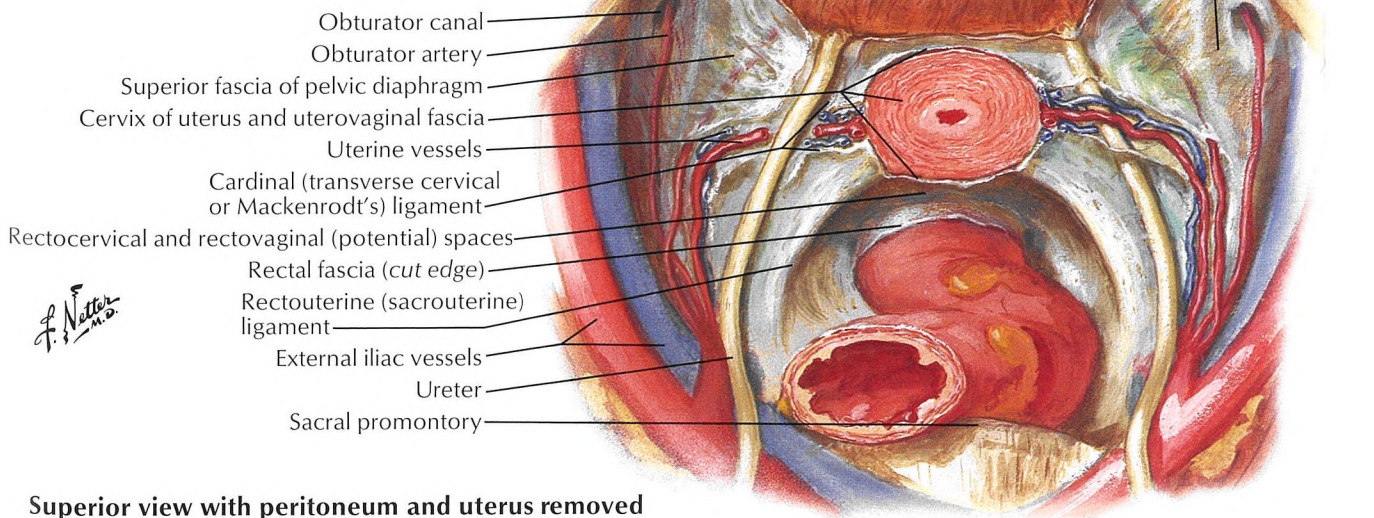

Superior view with peritoneum and uterus removed

Uterus, Vagina, and Supporting Structures

See also **Plates 400, 402, 404, 406, 412, 414, 415**

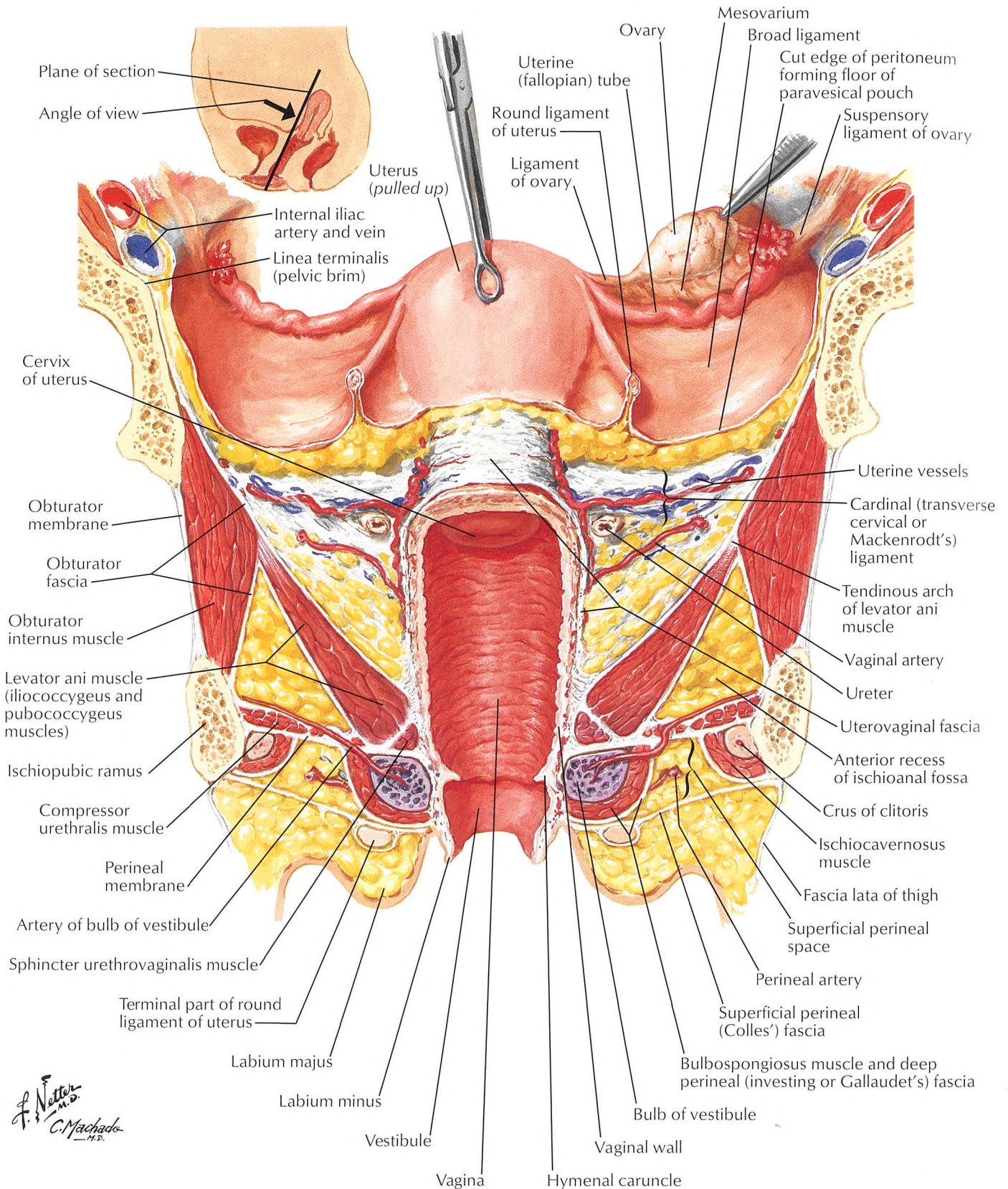

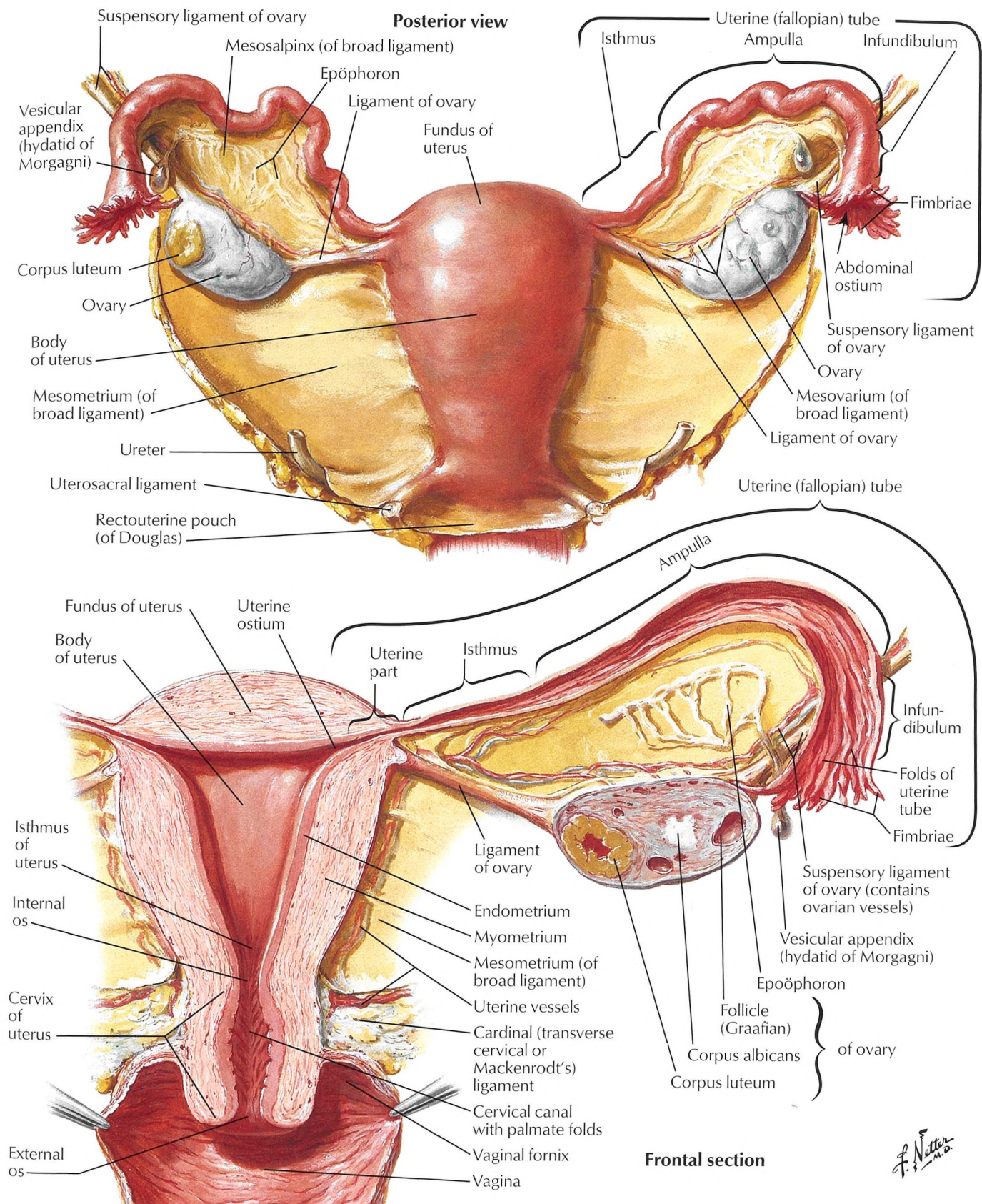

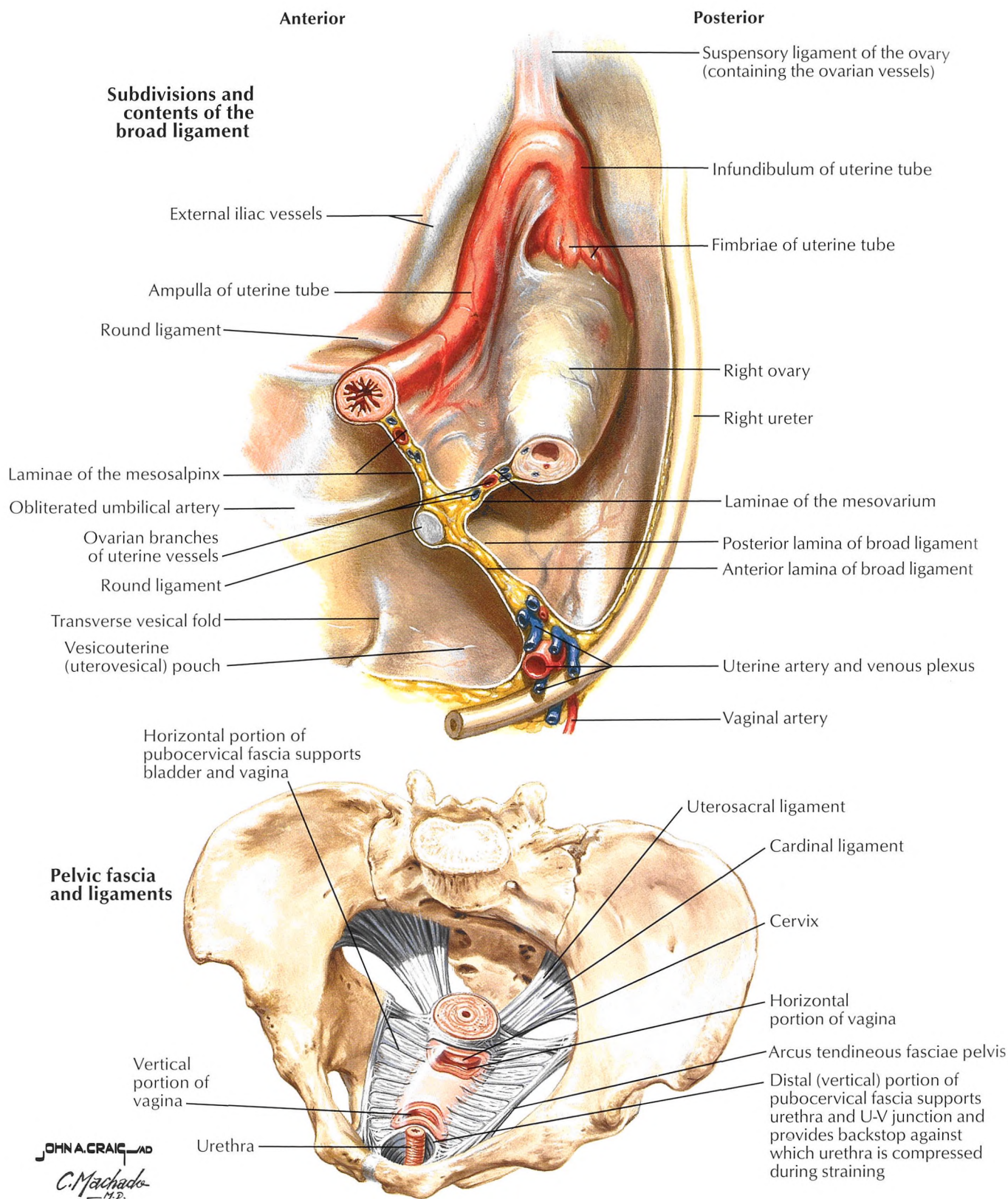

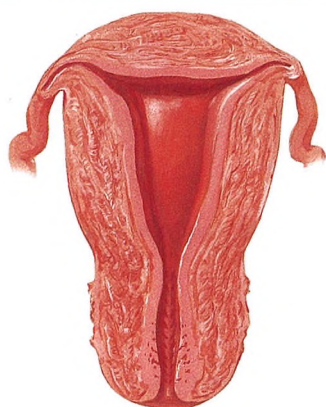

Adult
(nulliparous)



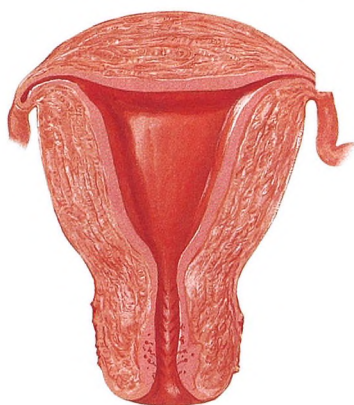

Adult
(parous)



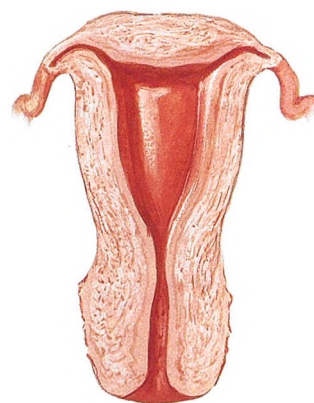

Adult
(postmenopausal)



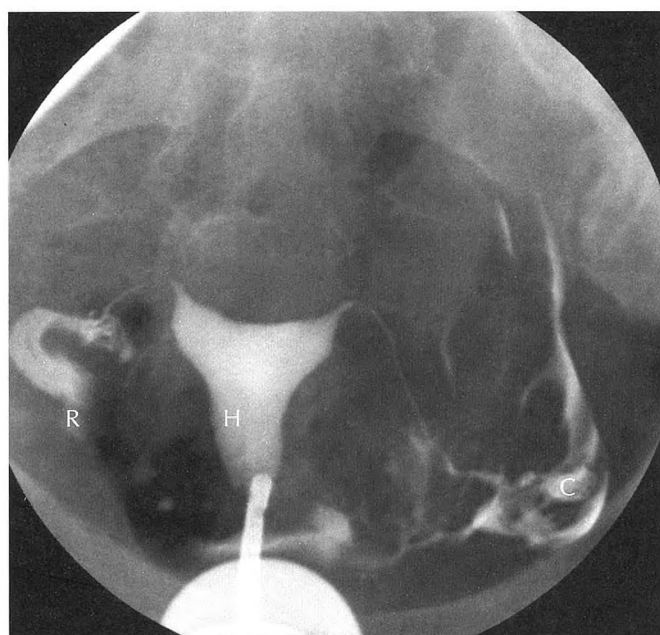

C Contrast medium in abdominal cavity

H Hysterosalpingogram uterus

R Right fallopian tube infection



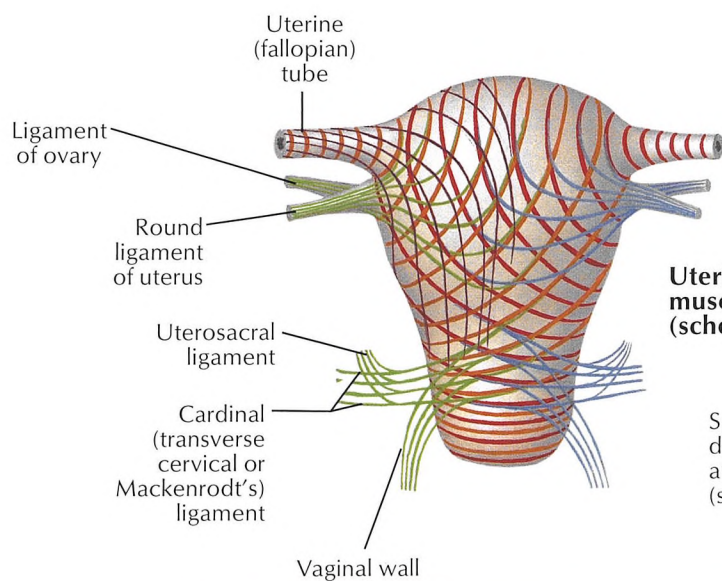

Uterine
musculature
(schema)

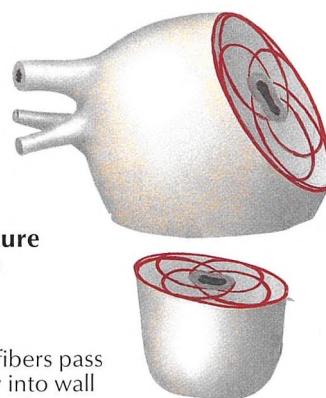

Spiral fibers pass
deeply into wall
and interlace
(schema)

F. Netter M.D.

Uterus: Position and Prolapse

Variations in position



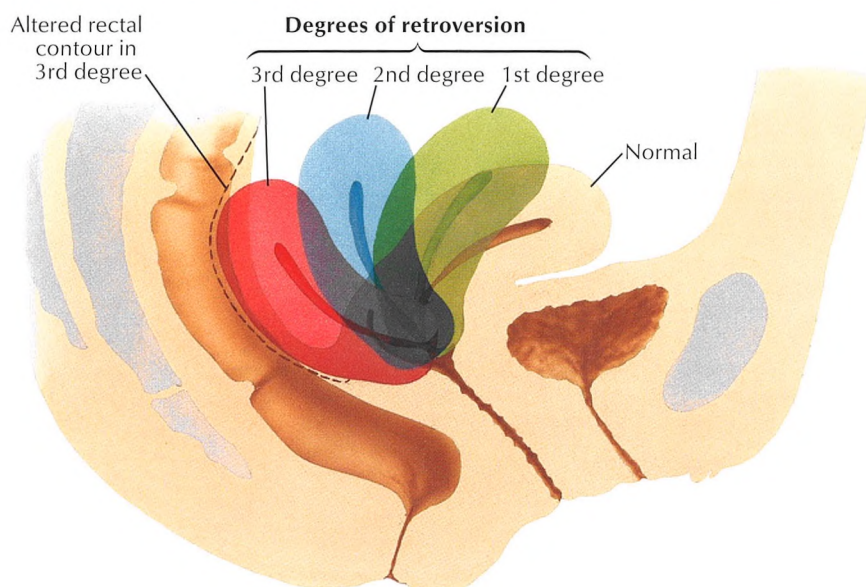

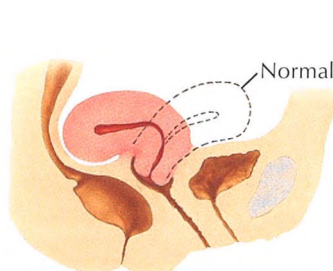

Retroflexion



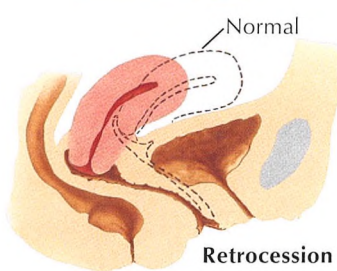

Retrocession



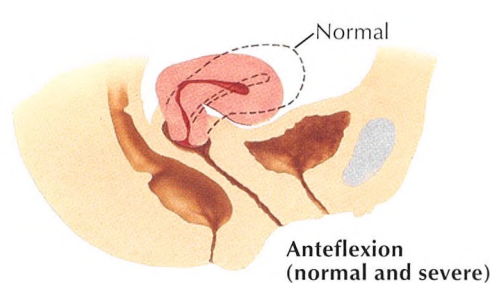

Antelexion
(normal and severe)

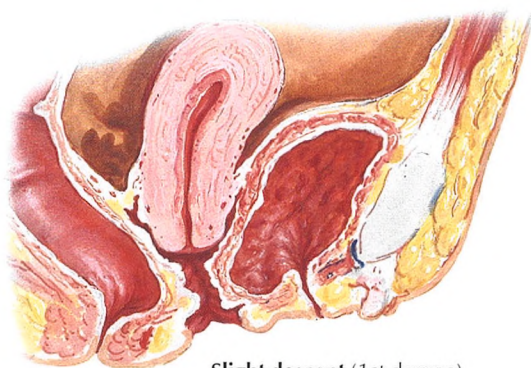

Slight descent (1st degree)

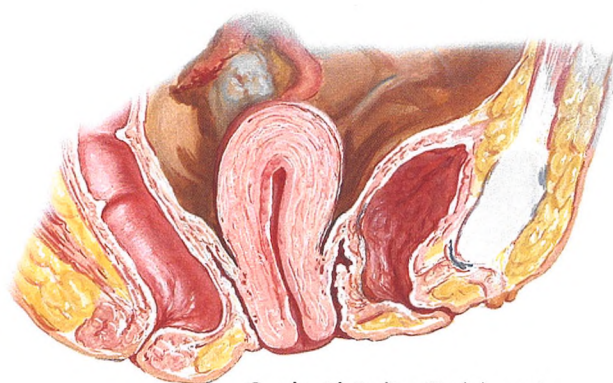

Cervix at introitus (2nd degree)

Uterine prolapse

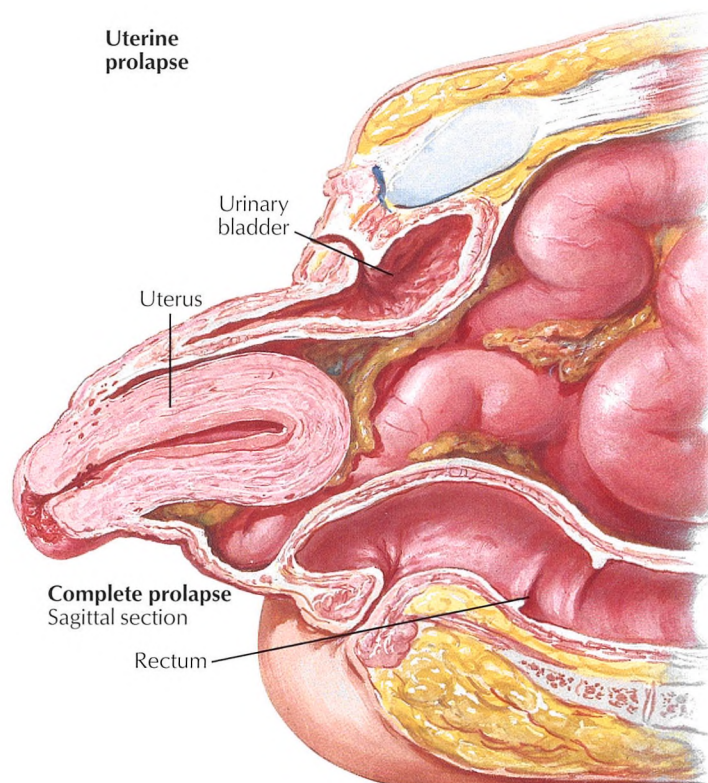

F. Netter M.D.

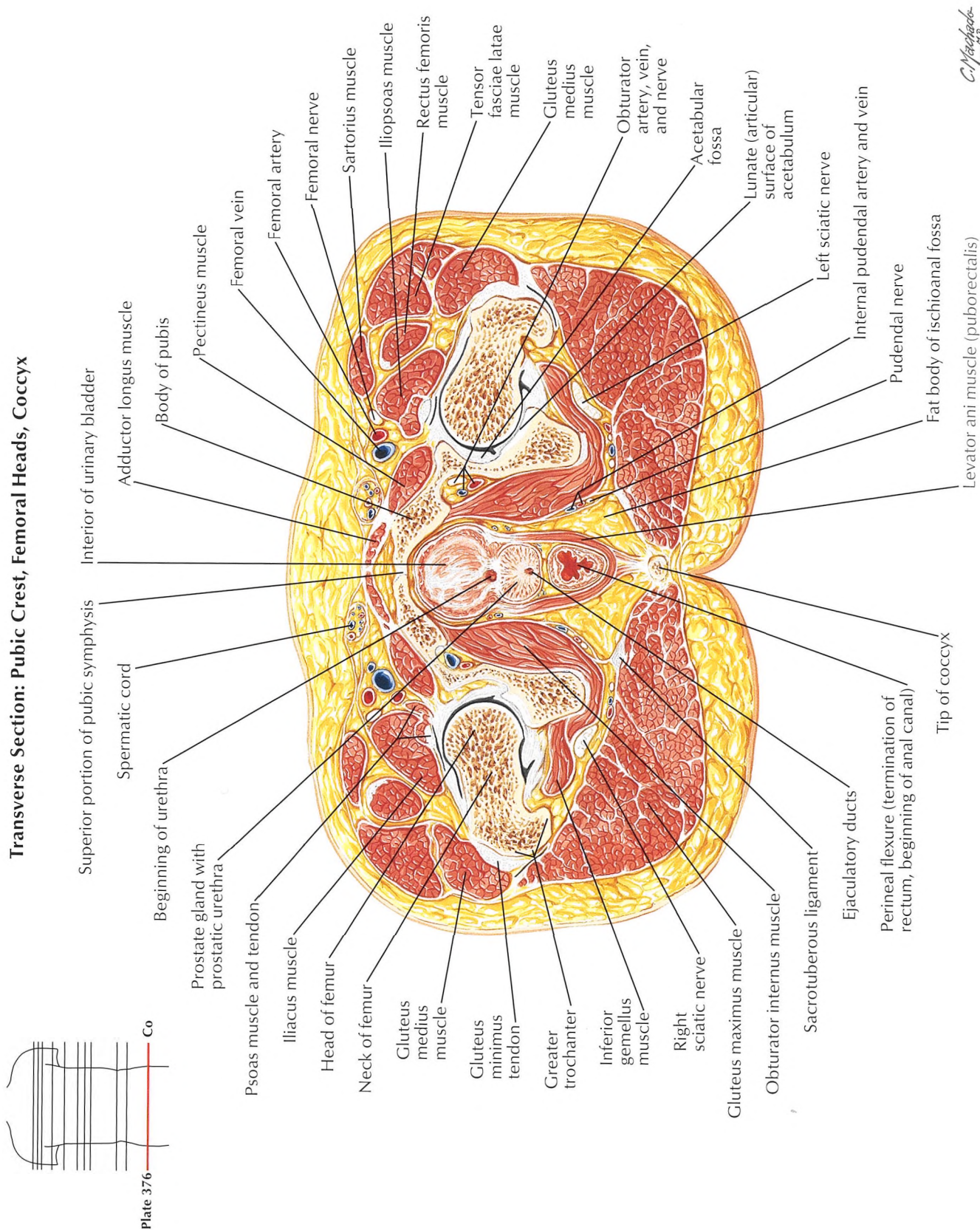

C. Machado

See also Plates 404, 406, 407, 413



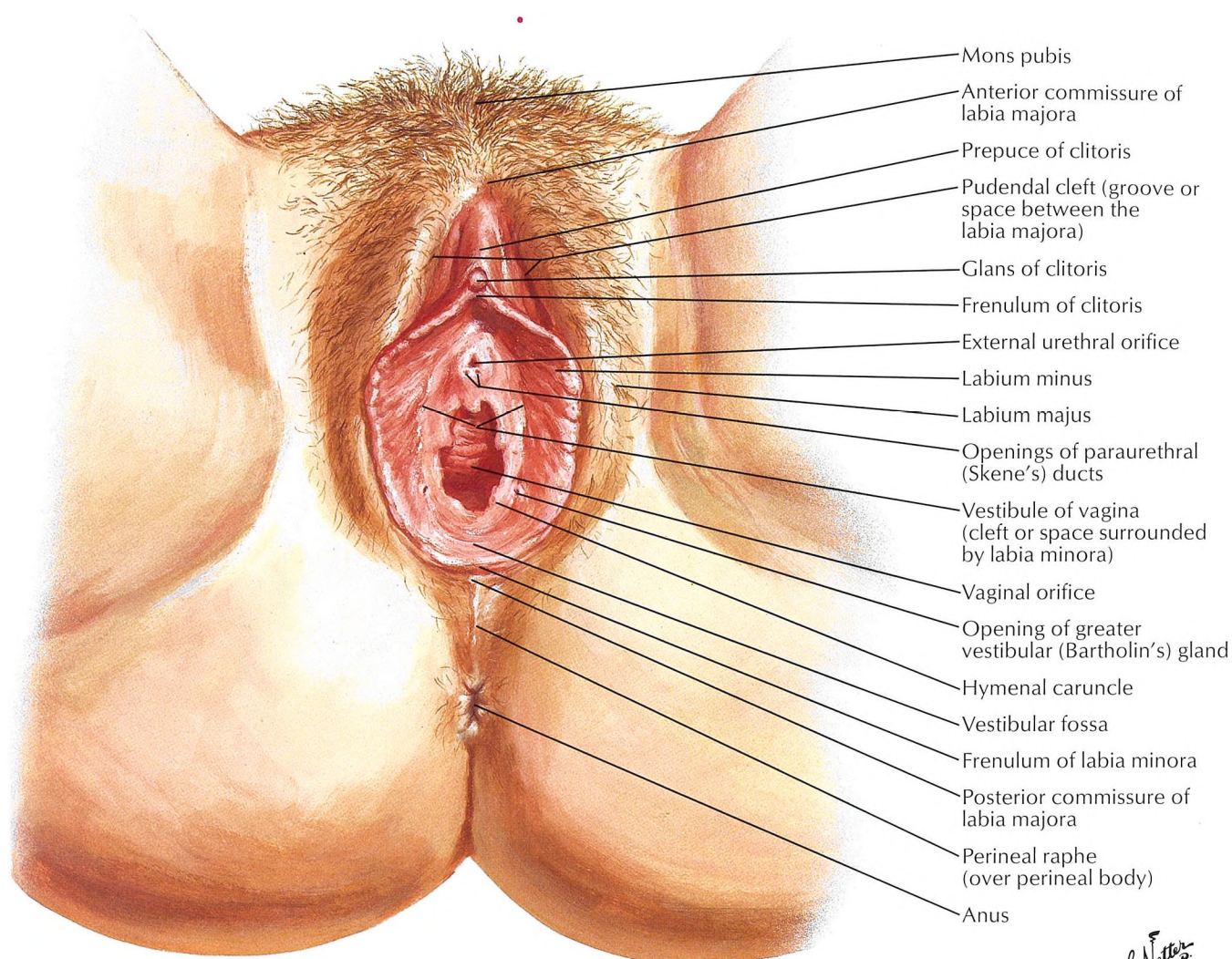

F. Netter M.D.



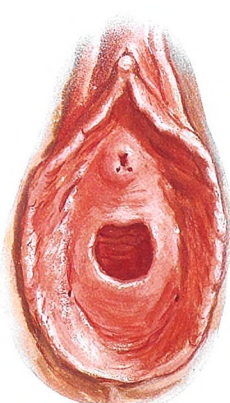

Annular hymen



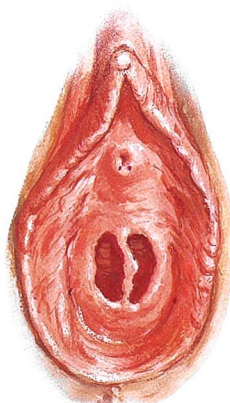

Septate hymen

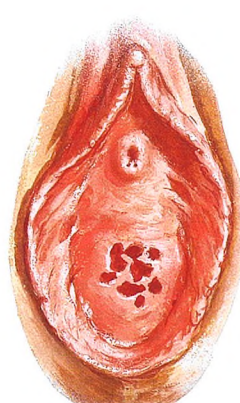

Cribriform hymen

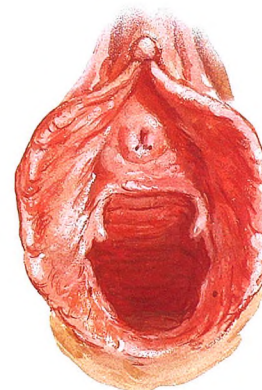

Parous introitus

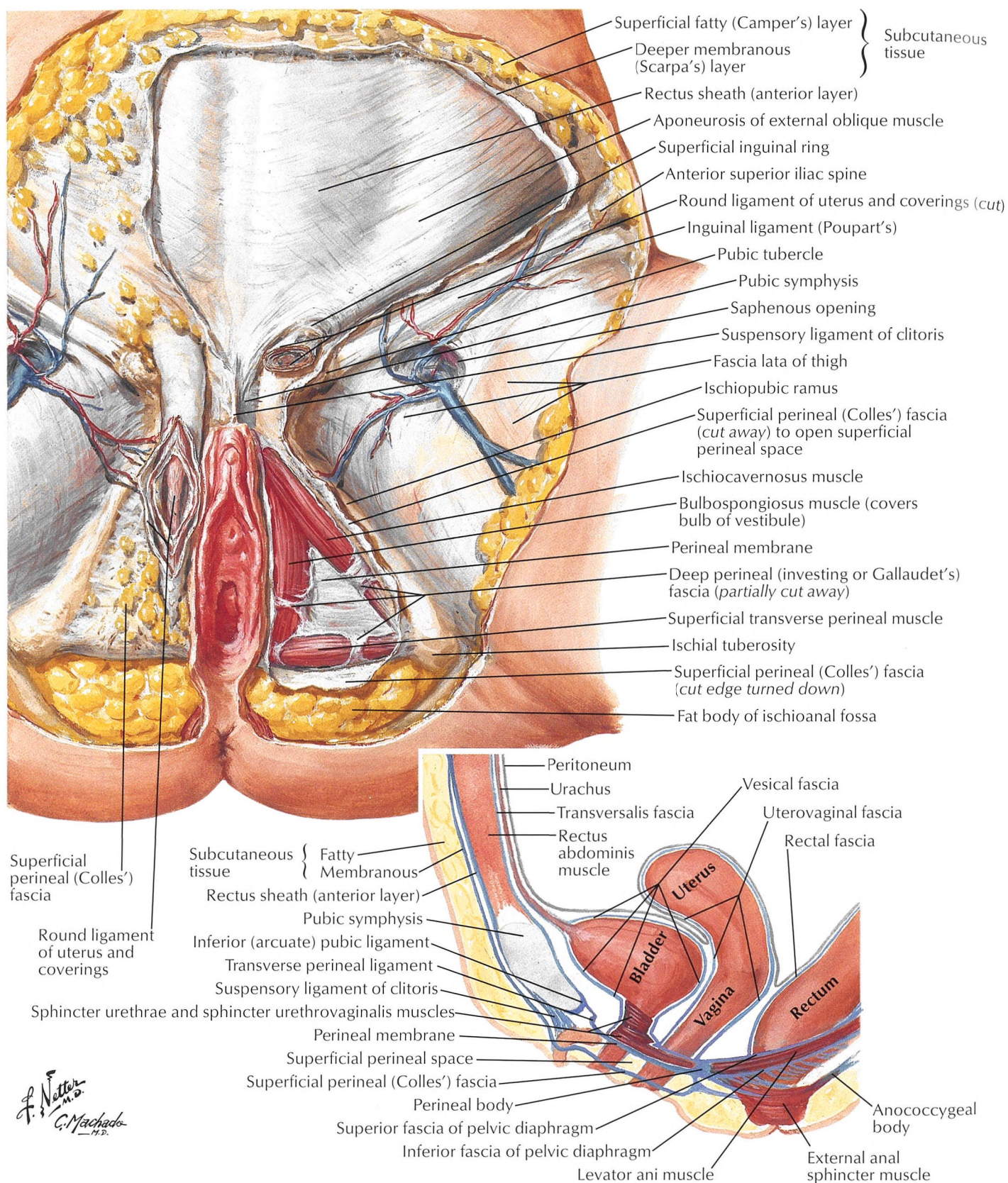

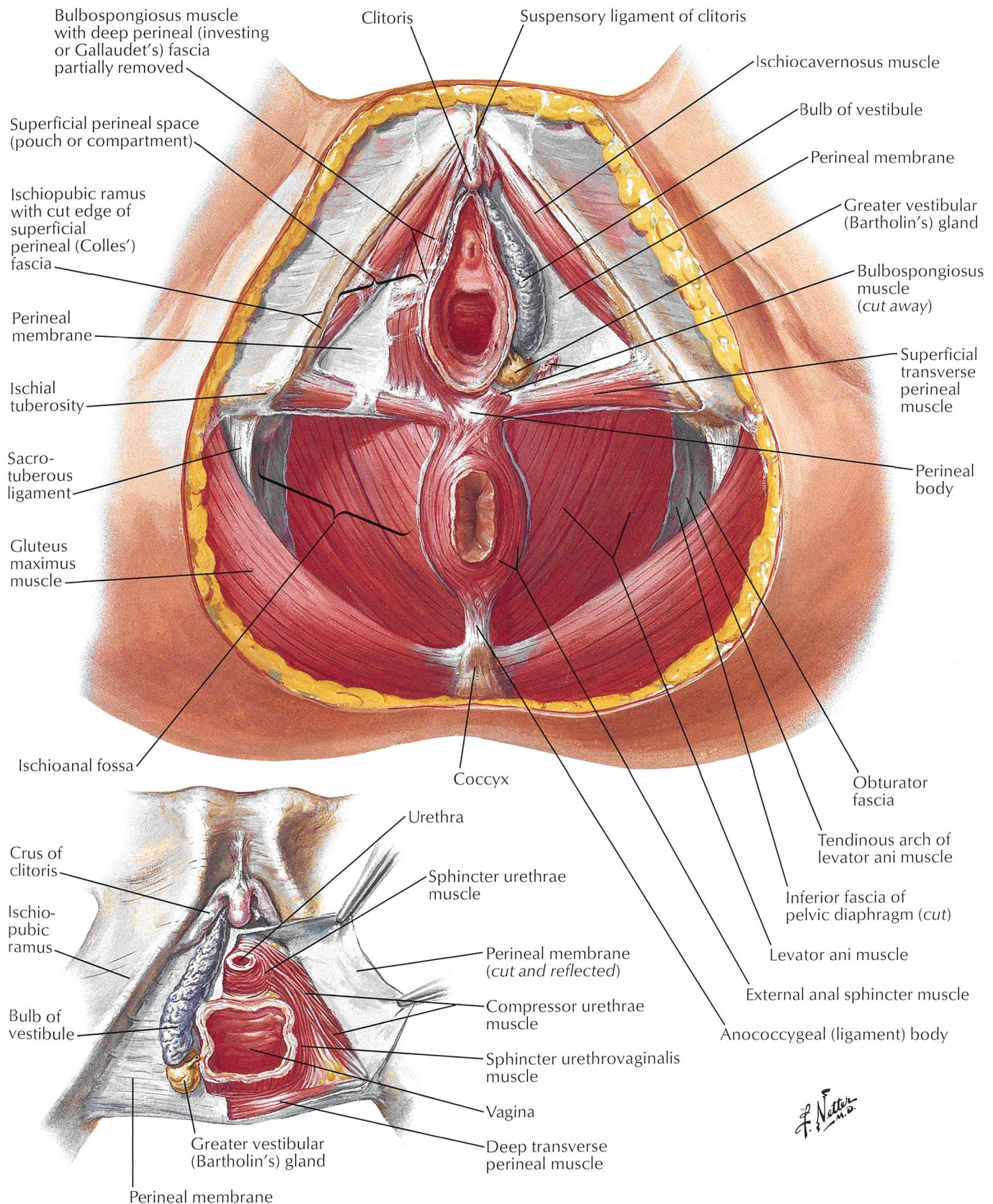

Male



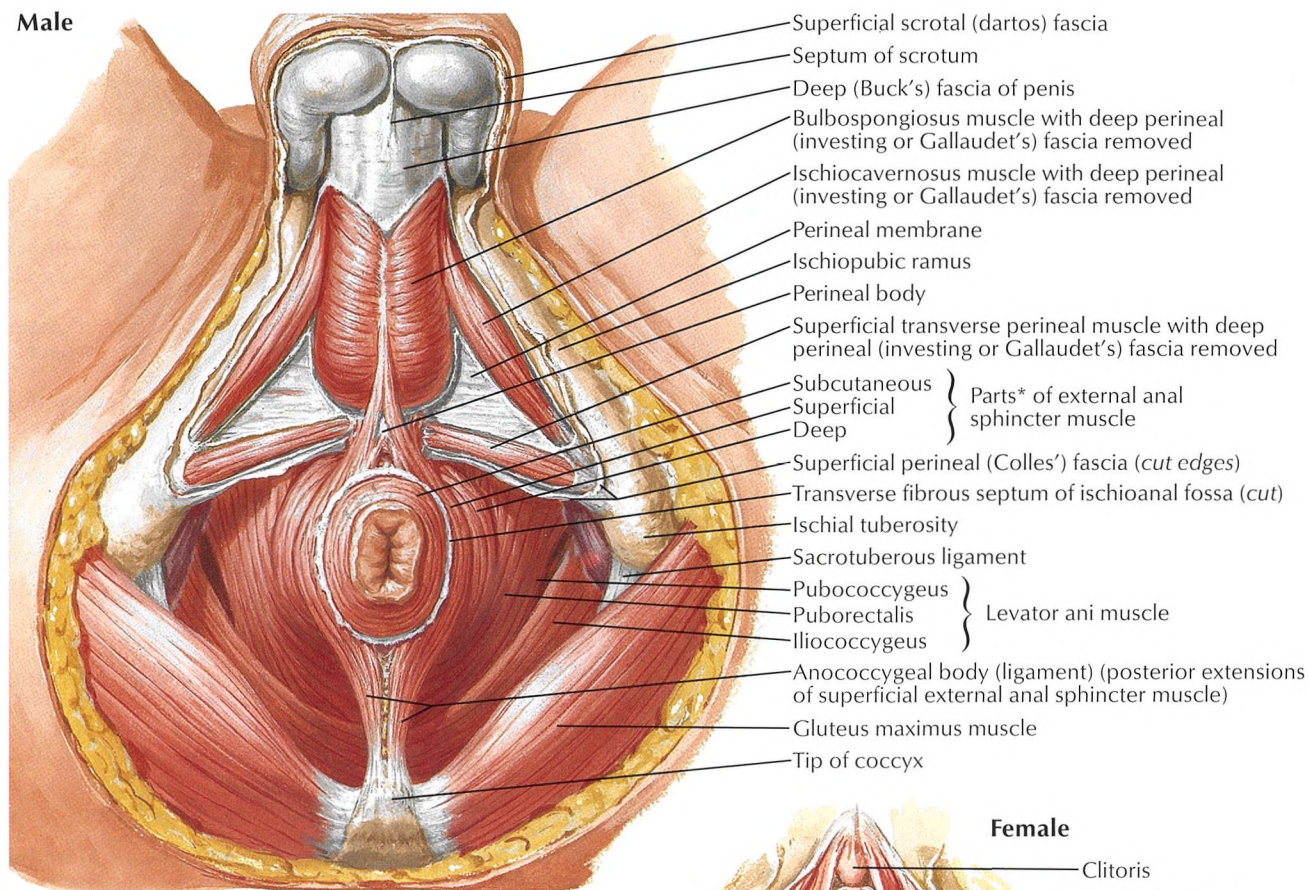

Female



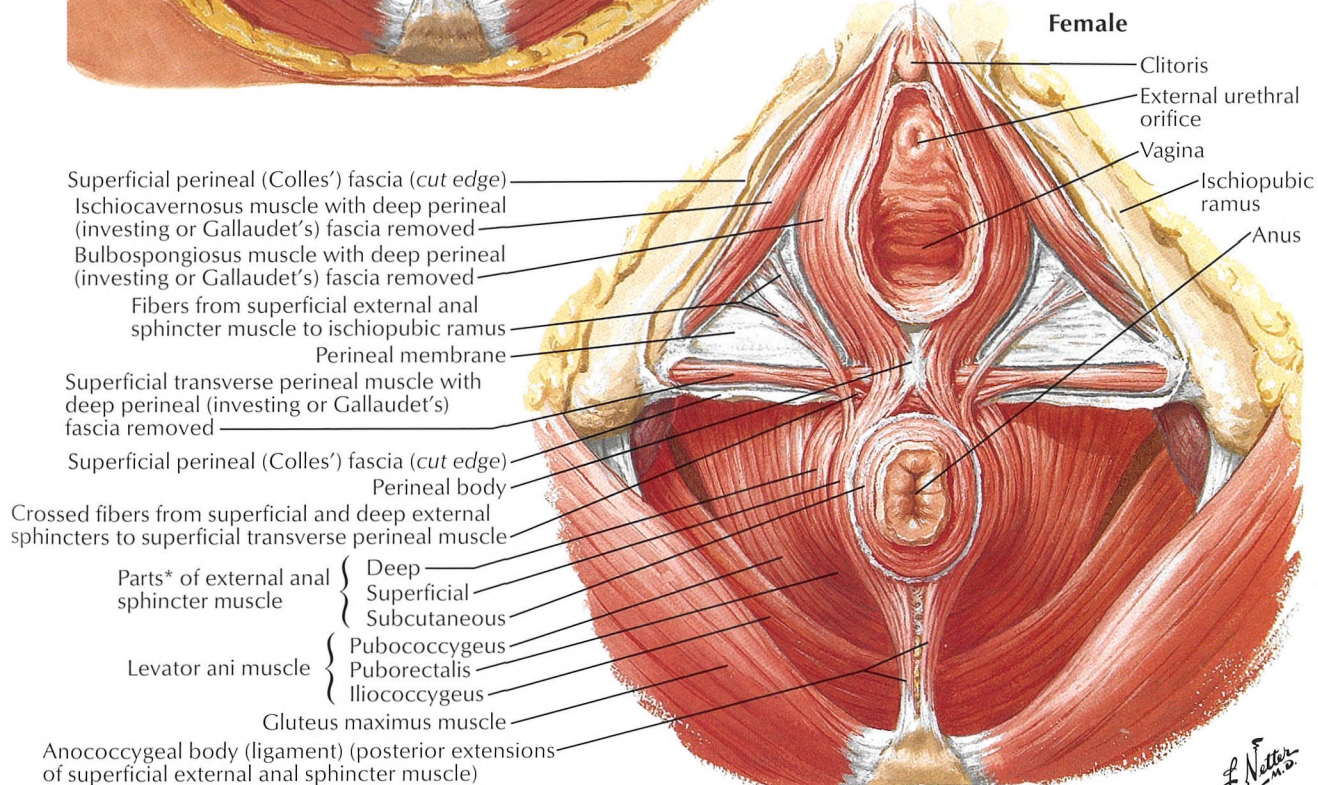

*Parts variable and often indistinct